doi:10.4317/medoral.23804

Leukocyte- and platelet-rich fibrin does not provide any additional benefit for tooth extraction in head and neck cancer patients post-radiotherapy: a randomized clinical trial

Luiz Felipe Palma^{1,2}, Marcelo Marcucci³, Cíntia Maria Remondes⁴, Leandro Chambrone^{1,5}

¹ PhD, MSc. Dentistry Program, Ibirapuera University. São Paulo, Brazil

² PhD. Discipline of Descriptive and Topographic Anatomy, Department of Morphology and Genetics, Federal University of São Paulo. São Paulo, Brazil

³ PhD. Stomatology and Oral and Maxillofacial Surgery Center, Heliópolis Hospital. São Paulo, Brazil

⁴ Stomatology and Oral and Maxillofacial Surgery Center, Heliópolis Hospital. São Paulo, Brazil

⁵ Unit of Basic Oral Investigation (UIBO), School of Dentistry, Universidad El Bosque. Bogota, Colombia

Correspondence: Rua da Moóca, 2518 cj13. 03104-002 São Paulo, SP, Brazil leandro chambrone@hotmail.com

Received: 13/03/2020 Accepted: 04/06/2020 Palma LF, Marcucci M, Remondes CM, Chambrone L. Leukocyte- and platelet-rich fibrin does not provide any additional benefit for tooth extraction in head and neck cancer patients post-radiotherapy: a randomized clinical trial. Med Oral Patol Oral Cir Bucal. 2020 Nov 1;25 (6):e799-804.

Article Number:23804 http://www.medicinaoral.com/	
© Medicina Oral S. L. C.I.F. B 96689336 - pISSN 1698-4447 - eISSN: 1698-6946	
eMail: medicina@medicinaoral.com	
Indexed in:	
Science Citation Index Expanded	
Journal Citation Reports	
Index Medicus, MEDLINE, PubMed	
Scopus, Embase and Emcare	
Indice Médico Español	
	© Medicina Oral S. L. C.I.F. B 96689336 - pISSN 1698-4447 - eISSN: 1698-6946 eMail: medicina@medicinaoral.com Indexed in: Science Citation Index Expanded Journal Citation Reports Index Medicus, MEDLINE, PubMed Scopus, Embase and Emcare

Abstract

Background: One of the most important complications of radiotherapy (RT) for head and neck cancer (HNC) is osteoradionecrosis (ORN) of the jaws, arising mainly from tooth extractions. Thus, the present study aimed to evaluate the efficacy of leukocyte- and platelet-rich fibrin (L-PRF) in preventing ORN following tooth extraction in postirradiated HNC patients, as well as other postoperative complications.

Material and Methods: 23 patients previously submitted to conventionally fractionated 3D-conformational RT for HNC underwent atraumatic tooth extractions with perioperative antibiotic therapy. Besides, they were randomly assigned to receive L-PRF clots to fill and cover the extraction sockets (n=11, Test Group) or not (n=12, Control Group). A visual analog scale was used to quantify postoperative pain on the 3rd and 7th days. For ORN diagnosis, patients were clinically assessed for up to 180 days. Other postoperative complications (edema, alveolitis, suture dehiscence, continuous bleeding, and oroantral communication) were also evaluated within this period.

Results: No case of ORN or another surgical complication was observed and there were no differences in the postoperative pain scores between the groups on the 3rd and 7th days.

Conclusions: L-PRF did not seem to provide any additional benefits than those achieved by the combination of the surgical and drug protocols used for tooth extractions in the post-irradiated HNC patients.

Key words: Radiotherapy, osteoradionecrosis, tooth extraction, head and neck cancer.

Introduction

One of the most severe, debilitating, and well-known complications of radiotherapy (RT) is osteoradionecrosis (ORN) of the jaw (1), which was first reported about 100 years ago (2). Despite several definitions based mainly on clinical features, the most accepted one proposes the presence of exposed devitalized irradiated bone that fails to heal over a period of 3-6 months (3) and without local tumor recurrence (4).

ORN has been declining recently thanks to technological advances in Radiation Oncology (5) but prevalence rates as high as 22.9% have yet been reported (6). In this sense, tooth extraction is recognized as the main triggering factor for ORN; however, it may also occur spontaneously in the presence of residual foci of periodontal or periapical diseases or trauma resulting from poorly adapted prostheses (7,8).

Platelet concentrates, biological autologous products obtained from the patient's blood, have been widely applied in medical areas to enhance tissue healing and stimulate angiogenesis due to cytokines, growth factors, and other proteins released by platelets (9). Leukocyte- and plateletrich fibrin (L-PRF), a second-generation platelet concentrate, has gained popularity in oral surgery also because of a slower, continuous release of growth factors when compared to other concentrates in vitro (10,11). Furthermore, the leukocytes presented in L-PRF may synthesize several pro- and anti-inflammatory cytokines as well (11). On one hand, there are some promising case reports on the ORN treatment performed with platelet concentrates: 1) plasma rich in growth factors (9), 2) combination of platelet-rich plasma (PRP), alloplastic graft, and allogeneic dental pulp stem cells (12), 3) PRP gel (13), 4) platelet gel (14), and 5) combination of simvastatin and platelet-rich fibrin (15). On the other hand, a double-blind, split-mouth, randomized clinical trial showed that PRP was not effective in preventing ORN following tooth extraction pre-RT (16).

In light of these facts and considering mainly the notable lack of evidence on this matter, the present study aims to evaluate whether the use of L-PRF could prevent ORN following tooth extraction in post-irradiated HNC patients, as well as the occurrence of other postoperative complications.

Material and Methods

- Study design, ethical issues, and patient recruitment This randomized clinical trial was conducted in the Stomatology and Oral and Maxillofacial Surgery Center at Heliópolis Hospital (São Paulo, Brazil) from August 2018 to November 2019 and adopting a convenience sample. The Research Ethics Committees of Ibirapuera University (#83264718.5.0000.5597) and Heliópolis Hospital (#82947318.4.0000.5449) had approved the study and then it was registered in the Brazilian Clinical Trials Registry – ReBEC (ID RBR-8y49vf [http://www.ensaiosclinicos.gov.br]).

Only patients requiring a single tooth extraction, 18 years of age or older, and presenting a history of conventionally fractionated 3D-conformational RT for HNC (cervicofacial and supraclavicular fossa fields) with total radiation dose between 60 and 70 Gy and no tumor local recurrence were considered eligible for inclusion in the study. The following exclusion criteria were also considered: systemic diseases or medications known to alter either healing processes (hard/soft tissues) or blood clotting, re-irradiation for recurrent tumors, and continuous use of medications for chronic pain.

- Study groups, clinical protocols, and procedures Patients were randomly assigned to receive surgical and drug protocols either with L-PRF clots to fill and cover the extraction sockets (Test Group) or without it (Control Group). For that, randomization was performed using a computer-generated table and the treatment code for each patient was allocated into a numbered, opaque, sealed envelope that was opened just before surgery.

The surgical protocol consisted of extraoral antisepsis with aqueous-based 2% chlorhexidine and intraoral with aqueous-based 0.2% chlorhexidine, vasoconstrictor-free local anesthesia with 3% Mepivacaine, and atraumatic surgical technique (careful syndesomotomy, no mucoperiosteal divulsion and osteotomy, tooth luxation and avulsion with forceps and elevators, vigorous curettage and copious socket irrigation with 0.9% saline solution, and the X suture technique with 4-0 monofilament nylon with no excessive tension). The drug recommendations were based on perioperative antibiotic therapy (Clindamycin 300mg every 8 hours for 10 days, with the first dose 3 days before the procedure) and postoperative pain medication, if necessary (Dipyrone - oral solution, 500mg every 6 hours, for up to 3 days). - L-PRF obtaining and clot manipulation

The biomaterial was obtained moments before surgery by peripheral venipuncture (superficial veins of the upper limb). A 20 mL blood sample was collected from each patient through a 21G push-button blood set (Vacuette Safety Blood Collection Set + Luer AdapterTM; Greiner Bio-one GmbH, Austria) with an appropriate holder (BD Vacutainer Single Use Holder™; BD, USA) into two vacuum tubes with clot activator (BD Vacutainer Serum Plus Blood Collection Tubes®; BD, USA). Immediately after the blood collection, both vacuum tubes were centrifuged (Daiki DT-4000 Centrifuge™; Ionlab Equipamentos Laboratoriais e Hospitalares Ltda, Brazil) under a ≈400 g relative centrifugal force for 12 minutes (17). L-PRF clots were then isolated and gently compressed using a sterile metal plate. Finally, the extraction socket was filled with one clot chopped and the other was used to cover the wound with stabilization by the X suture technique (Fig. 1).

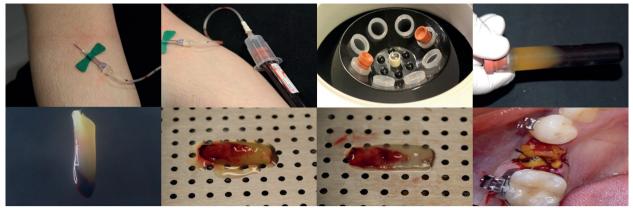

Fig. 1: L-PRF clot obtaining, manipulation, and surgical application. From left to right and up to down: venipuncture; blood collection; centrifugation; L-PRF clot in a vacuum tube (red blood corpuscles at the bottom, platelet-poor plasma on the top, and fibrin clot in the middle); L-PRF clot isolated from the other blood components; L-PRF clot transferred to an especially designed kit; L-PRF clot after gentle compression; and a socket filled and covered with L-PRF clots.

- Evaluation of surgical outcomes

A visual analog scale composed of a horizontal line presenting values from 0 (no pain) to 10 (the worst pain imaginable) and cartoon faces with different expressions was given to the patients after surgery and instructions on it were also provided. They were asked about pain at the tooth extraction site on the 3rd day by phone call and in-person on the 7th day, during the appointment for stitch removal. Other postoperative complications such as edema, alveolitis, suture dehiscence, continuous bleeding, and oroantral communication were also evaluated. For ORN diagnosis, patients were clinically assessed for up to 180 days.

- Data synthesis

The patients' demographic characteristics, individual habits, information on oncological treatments and tumors, and the tooth extraction outcomes were organized using the ExcelTM software (Microsoft, USA) and then submitted to both descriptive and inferential statistical analyses by the Statistics Package for Social Sciences v21.0TM software (SPSS Inc., USA). The Shapiro-Wilk test was used to check data distribution and the Student's T- and Chi-square tests were applied to identify differences between groups, with a P-value < 0.05 indicating statistical significance.

Results

- Sample homogeneity

Twenty-three patients were involved in the study, totaling 12 in the Control Group and 11 in the Test Group.

The average age in the Control Group was 65.5 (\pm 10.4) years (range 49-82) and in the Test Group was 59.2 (\pm 8.1) years (range 49-79), with no statistically significant difference (Student's T-test; P = 0.122). Likewise, there was no difference (Chi-square test) between the groups regarding sex, skin color, tobacco use, alcohol use, primary tumor location, histological tumor type, total radiation dose, post-RT period, chemotherapy, and oncology surgery. Detailed data on the patients' characteristics are in Table 1 and on the oncological treatments and tumors in Table 2.

		Control Group	Test Group	P
Sex	Female	2 (16.7%)	2 (18.2%)	0.924
	Male	10 (83.3%)	9 (81.8%)	0.924
	Black	3 (25%)	3 (25%) 2 (18.2%)	
Skin color	Brown	3 (25%)	5 (45.5%)	0.589
	White	6 (50%)	4 (36.4%)	
Tobacco use	Current	2 (16.7%)	3 (27.3%)	
	Previous	6 (50%)	7 (63.6%)	0.361
	No	4 (33.3%)	1 (9.1%)	
Alcohol use	Current	3 (25%)	2 (18.2%)	
	Previous	7 (58.3%)	7 (63.6%)	0.925
	No	2 (16.7%)	2 (18.2%)]

Table 1: Patients' additional data.

There was no statistically significant difference between groups (Chi-square test).

Table 2: Patients' tumors and oncologic treatments.

		Control Group	Test Group	Р
Primary tumor location	Larynx	5 (41.7%)	3 (27.3%)	
	Oral cavity	1 (8.3%)	5 (45.5%)	0.105
	Parotid gland 0 (0%) 1		1 (9.1%)	0.105
	Pharynx	6 (50%)	2 (18.2%)	
	Carcinoma ex pleomorphic adenoma	0 (0%)	1 (9.1%)	0.286
Histological tumor type	Squamous cell carcinoma	12 (100%)	10 (90.9%)	0.280
	60-65 Gy	3 (25%)	4 (36.4%)	
Total radiation dose	66-69 Gy 4 (33.3%) 4 (36		4 (36.4%)	0.652
	70 Gy	5 (41.7%)	3 (27.3%)]
	Up to a year	1 (8.3%)	1 (9.1%)	
	1-3 years	1 (8.3%)	4 (36.4%)	1
Post-radiotherapy period	3-5 years	1 (8.3%)	3 (27.3%)	0.161
	5-7 years	3 (25%)	0 (0%)	0.101
	7-9 years	2 (16.7%)	0 (0%)	1
	Over 9 years	4 (33.3%)	3 (27.3%)	1
Chemotherapy	Yes	5 (41.7%)	6 (54.5%)	0.527
	No	7 (58.3%)	5 (45.5%)	0.537
	Yes	6 (50%)	7 (63.6%)	0.510
Oncologic surgery	No	6 (50%)	4 (36.4%)	0.510

There was no statistically significant difference between groups (Chi-square test).

- Surgical procedures and outcomes

Eight upper (66.7%) and 4 lower teeth (33.3%) were extracted in the Control Group and 4 upper (36.4%) and 7 lower teeth (63.6%) in the Test Group, with no statistically significant difference (Chi-square test; P = 0.537). More information on the tooth extraction sites is presented in Table 3.

Only one patient from the Test Group experienced postoperative pain on the 3rd day, reporting a score of 2. Anyway, no difference between the groups was obtained as well (Student's T-test; P = 0.307).

No case of ORN development and postoperative complications was identified in any patient. The surgical outcomes are shown in detail in Table 4. Table 3: Tooth extraction sites.

		Control Group	Test Group
Maxillae	Incisives	1 (8.3%)	2 (18.2%)
	Canines	0 (0%)	0 (0%)
	Premolars	3 (25%)	1 (9.1%)
	Molars	4 (33.3%)	1 (9.1%)
Mandible	Incisives	2 (16.7%)	3 (27.3%)
	Canines	0 (0%)	0 (0%)
	Premolars	0 (0%)	0 (0%)
	Molars	2 (16.7%)	4 (36.4%)

There was no statistically significant difference between groups (Chi-square test; P = 0.537).

		Control Group	Test Group	Р
Osteoradionecrosis development	Yes	0 (0%)	0 (0%)	
	No	12 (100%)	11 (100%)	-
Postoperative complications	Yes	0 (0%)	0 (0%)	
	No	12 (100%)	11 (100%)	-
	3 rd day	0 (±0)	0.2 (±0.6)	0.307
Mean pain score	7 th day	0 (±0)	0 (±0)	-

 Table 4: Surgical outcomes.

There was no statistically significant difference between groups (Student's T-test).

Discussion

The present study aimed at investigating the use of L-PRF in tooth extraction sites of HNC patients post-RT, considering ORN development and other postoperative complications. The results from both study groups were highly satisfactory and may be considered of great clinical relevance due to the difficulties in the treatment of ORN and the related symptoms (e.g., localized mild algesia, dysesthesia, halitosis, severe pain, orocutaneous fistulas, and even pathological fractures) (18).

The design and hypothesis of the current study were mainly based on the likely benefits of L-PRF for ordinary tooth extractions in healthy patients: soft tissue and bone healing improvement, inflammation control, and postoperative pain reduction (19). These effects are thought to occur as L-PRF is a rich source of growth factors, cytokines, and other proteins (e.g., transforming growth factor β , platelet-derived growth factor, and vascular endothelial growth factor), which may impact positively on healing processes such as angiogenesis and immune control (20). Moreover, L-PRF seems to induce and stimulate the proliferation of osteoblasts, fibroblasts, and keratinocytes, as well as to promote an important differentiation of osteoblasts (19). Further advantages include mechanical protection to surgical wounds, ease of preparation and manipulation, and low cost (20).

Considering the probable role of microorganisms in ORN pathophysiology, perioperative systemic antibiotic administration might be rationale and was adopted here as a protocol; however, several different drug regimens and success rates have already been reported in the literature (8,21). Although there has been not enough evidence to support the prevention of alveolitis and infections in non-irradiated patients and taking into account all possible adverse effects, any minor clinical benefit would justify the use of prophylactic antibiotic therapy because of ORN morbidity and severity (22). Moreover, antibiotics are easy to administer and widely available (7).

Despite the conflicting results of other studies and a slight preference for a drug from the penicillin family due to the affectivity against most oral bacteria (22), clindamycin was administered. It is active against most strains of Staphylococcus aureus, several other grampositive cocci, and gram-negative anaerobic pathogens (23), and is a good option for β -lactam-allergic patients. Clindamycin also provides good penetration into bone tissue, has been historically successful in the treatment of osteomyelitis (23), and is available for free in the Brazilian Public Health System.

Atraumatic surgical technique, alveoloplasty to remove bone spicules, primary wound closure without tension, a reduced number of teeth extracted per session (24), minimal periosteum divulsion, vasoconstrictor-free local anesthesia, and mouthwashes with chlorhexidine have been proposed as preventive factors for ORN following tooth extractions (8). Most of them were applied in this study, except for alveoloplasty and primary wound closure (avoiding periosteal divulsion or excessive tension at the edges) and mouthwashes with antiseptic solutions (aiding to maintain clot stability into the extraction sockets and the L-PRF clots over the surgical wounds).

To the best of the authors' knowledge, there is no similar study on L-PRF in combination or not with surgical and drug protocols for tooth extractions in HNC patients post-RT. Although the current results are encouraging, they should be interpreted with caution mainly because of the limited sample size. Likewise, some factors that would increase the risk of ORN such as the period between RT completion and tooth extraction (25), concomitant chemotherapy (26), current alcohol and tobacco use (4,5), and the lack of accurate data on the total radiation dose delivered to each tooth extraction site (21) can be considered study bias.

The authors, however, in an attempt to mitigate the discrepancy among demographic characteristics of the study individuals, recruited only those who underwent conventionally fractionated 3D-conformal RT with cervicofacial and supraclavicular fossa fields, giving strong evidence that the extraction sites received substantial radiation total doses. As such, patients submitted to other techniques (e.g., hyperfractioned regimen, brachytherapy, intensity-modulated RT) were not considered for the analyses. Furthermore, the lack of any statistically significant difference between both groups regarding the patients' variables indicates an adequate sample homogeneity.

In summary, within the limitations of this study, the use of L-PRF in tooth extractions for HNC patients post-RT did not seem to offer any additional benefit over to the surgical and drug protocols proposed.

References

1. Grisar K, Schol M, Schoenaers J, Dormaar T, Coropciuc R, Vander Poorten V, *et al.* Osteoradionecrosis and medication-related osteonecrosis of the jaw: similarities and differences. Int J Oral Maxillofac Surg. 2016;45:1592-9.

2. Dhanda J, Pasquier D, Newman L, Shaw R. Current concepts in osteoradionecrosis after head and neck radiotherapy. Clin Oncol. 2016;28:459-66.

3. Manzano BR, Santaella NG, Oliveira MA, Rubira CMF, Santos PS da S. Retrospective study of osteoradionecrosis in the jaws of patients with head and neck cancer. J Korean Assoc Oral Maxillofac Surg. 2019;45:21-8.

4. Costa DA, Costa TP, Netto EC, Joaquim N, Ventura I, Pratas AC, *et al*. New perspectives on the conservative management of osteoradionecrosis of the mandible: A literature review. Head Neck. 2016;38:1708-16.

5. Moon DH, Moon SH, Wang K, Weissler MC, Hackman TG, Zanation AM, *et al.* Incidence of, and risk factors for, mandibular osteoradionecrosis in patients with oral cavity and oropharynx cancers. Oral Oncol. 2017;72:98-103. 6. Niewald M, Barbie O, Schnabel K, Engel M, Schedler M, Nieder C, *et al.* Risk factors and dose-effect relationship for osteoradionecrosis after hyperfractionated and conventionally fractionated radiotherapy for oral cancer. Br J Radiol. 1996;69:847-51.

7. Nabil S, Samman N. Incidence and prevention of osteoradionecrosis after dental extraction in irradiated patients: a systematic review. Int J Oral Maxillofac Surg. 2011;40:229-43.

8. Al-Bazie S, Bahatheq M, Al-Ghazi M, Al-Rajhi N, Ramalingam S. Antibiotic protocol for the prevention of osteoradionecrosis following dental extractions in irradiated head and neck cancer patients: a 10 years prospective study. J Cancer Res Ther. 2016;12:565-70.

9. Gallesio G, Del Fabbro M, Pol R, Mortellaro C, Mozzati M. Conservative treatment with plasma rich in growth factors-Endoret for osteoradionecrosis. J Craniofac Surg. 2015;26:731-6.

10. Canellas JV dos S, da Costa RC, Breves RC, de Oliveira GP, Figueredo CM da S, Fischer RG, *et al.* Tomographic and histomorphometric evaluation of socket healing after tooth extraction using leukocyte- and platelet-rich fibrin: a randomized, single-blind, controlled clinical trial. J Cranio-Maxillofacial Surg. 2020;48:24-32.

11. Mourão CF de AB, de Mello-Machado RC, Javid K, Moraschini V. The use of leukocyte- and platelet-rich fibrin in the management of soft tissue healing and pain in post-extraction sockets: a randomized clinical trial. J Cranio-Maxillofacial Surg. 2020;48:452-7.

12. Manimaran K, Sankaranarayanan S, Ravi V, Elangovan S, Chandramohan M, Mahendra Perumal S. Treatment of osteoradionecrosis of mandible with bone marrow concentrate and with dental pulp stem cells. Ann Maxillofac Surg. 2014;4:189-92.

13. Scala M, Gipponi M, Mereu P, Strada P, Corvò R, Muraglia A, *et al.* Regeneration of mandibular osteoradionecrosis defect with platelet rich plasma gel. In Vivo (Brooklyn). 2010;24:889-93.

14. Piccin A, Di Pierro AM, Tagnin M, Russo C, Fustos R, Corvetta D, *et al.* Healing of a soft tissue wound of the neck and jaw osteoradionecrosis using platelet gel. Regen Med. 2016;11:459-63.

15. Baliga M, Chakraborty S, Kumari T, Tusharbhai DM, Sarkar S. Is there a role for PRF with simvastatin in stage I osteoradionecrosis? Oral Oncol. 2018;87:177-8.

16. Batstone MD, Cosson J, Marquart L, Acton C. Platelet rich plasma for the prevention of osteoradionecrosis. a double blinded randomized cross over controlled trial. Int J Oral Maxillofac Surg. 2012;41:2-4.

17. Dohan Ehrenfest DM, Pinto NR, Pereda A, Jiménez P, Corso M Del, Kang BS, *et al.* The impact of the centrifuge characteristics and centrifugation protocols on the cells, growth factors, and fibrin architecture of a leukocyte- and platelet-rich fibrin (L-PRF) clot and membrane. Platelets. 2018;29:171-84.

Nadella KR, Kodali RM, Guttikonda LK, Jonnalagadda A. Osteoradionecrosis of the jaws: clinico-therapeutic management: a literature review and update. J Maxillofac Oral Surg. 2015;14:891-901.
 Ritto FG, Pimentel T, Canellas JVS, Junger B, Cruz M, Medeiros PJ. Randomized double-blind clinical trial evaluation of bone healing after third molar surgery with the use of leukocyte- and plateletrich fibrin. Int J Oral Maxillofac Surg. 2019;48:1088-93.

20. Marenzi G, Riccitiello F, Tia M, Di Lauro A, Sammartino G. Influence of leukocyte- and platelet-rich fibrin (L-PRF) in the healing of simple postextraction sockets: a split-mouth study. Biomed Res Int. 2015;2015:369273.

21. Epstein JB, Rea G, Wong FLW, Spinelli J, Stevenson-More P. Osteonecrosis: study of the relationship of dental extractions in patients receiving radiotherapy. Head Neck Surg. 1987;10:48-54.

22. McLeod NMH, Bater MC, Brennan PA. Management of patients at risk of osteoradionecrosis: results of survey of dentists and oral & maxillofacial surgery units in the United Kingdom, and suggestions for best practice. Br J Oral Maxillofac Surg. 2010;48:301-4.

23. Naal FD, Salzmann GM, von Knoch F, Tuebel J, Diehl P, Gradinger R, *et al.* The effects of clindamycin on human osteoblasts *in vitro*. Arch Orthop Trauma Surg. 2008;128:317-23.

24. Koga DH, Salvajoli JV, Kowalski LP, Nishimoto IN, Alves FA. Dental extractions related to head and neck radiotherapy: ten-year experience of a single institution. Oral Surgery, Oral Med Oral Pathol Oral Radiol Endodontology. 2008;105:3-8.

25. Wahl MJ. Osteoradionecrosis prevention myths. Int J Radiat Oncol Biol Phys. 2006;64:661-9.

26. Huang YF, Liu SP, Muo CH, Tsai CH, Chang CT. The association between dental therapy timelines and osteoradionecrosis: a nationwide population-based cohort study. Clin Oral Investig. 2020;24:455-63.

Funding

Nothing to declare.

Conflict of interest

The authors declared no conflict of interest.

Ethics

Approval was obtained from the Research Ethics Committees of Ibirapuera University (#83264718.5.0000.5597) and Heliópolis Hospital (#82947318.4.0000.5449). The procedures used in this study adhere to the tenets of the Declaration of Helsinki.

Authors contributions

LFP - Contributions to the conception and design of the study, data collection, and analysis and interpretation of data. Drafting, revision, and final approval of the paper.

LC - Contributions to the conception and design of the study and analysis and interpretation of data. Drafting, revision, and final approval of the paper.

MM and CMR - Contributions to data collection and analysis and interpretation of data. Drafting, revision, and final approval of the paper.