Diagnostic evaluation of serial sections of labial salivary gland biopsies in Sjögren's syndrome

Giuseppe Alessandro Scardina¹, Giovanni Spanò³, Francesco Carini², Michele Spicola³, Vincenzo Valenza², Pietro Messina¹, Emiliano Maresi³

(1) Department of Oral Science-University of Palermo

(2) Department of Experimental Medicine-Section of Human Anatomy-University of Palermo

(3) Department of Pathological Anatomy-University of Palermo. Italy

Correspondence: Dr. Giuseppe Alessandro Scardina University of Palermo Department of Oral Science "G. Messina" via Del vespro,129 90127 Palermo. Italy Email: alescard@msn.com

Received: 6-01-2007 Accepted: 10-06-2007

Indexed in: -Index Medicus / MEDLINE / PubMed -EMBASE, Excerpta Medica -SCOPUS -Indice Médico Español -IBECS

Scardina GA, Spanò G, Carini F, Spicola M, Valenza V, Messina P, Maresi E. Diagnostic evaluation of serial sections of labial salivary gland biopsies in Sjögren's syndrome. Med Oral Patol Oral Cir Bucal. 2007 Dec 1;12(8):E565-8. © Medicina Oral S. L. C.I.F. B 96689336 - ISSN 1698-6946

ABSTRACT

Objectives: Sjögren's syndrome is a chronic inflammatory disease. The detection of chronic inflammatory infiltrates containing >50 lymphocytes (lymphocytic focus) per 4 mm2 tissue in minor salivary gland biopsies is a diagnostic parameter of the disease. The aim of the study was to examine if an increase in the tissue area of a single minor labial salivary gland biopsy through serial histological sections in patients affected by primary Sjögren's syndrome could facilitate the detection of the diagnostic focus score (grades >1 or >2).

Methods: We observed 24 labial salivary gland biopsies from patients affected by primary Sjögren's syndrome, diagnosed according to the clinical-laboratory criteria proposed by the American-European Consensus Group.

The analysis was carried out on sections (n = 72) obtained at three different levels at 200 micrometers from one another. The serial sections regarding the 3 levels were reviewed by the same oral pathologist, who detected both the total number of foci, and their surface, calculating a cumulative focus score.

Results: No significant correlation was found between the number of lobules per histological section and the focus score (Pearson correlation 0.363, p=0.01). No significant variation in focus score distribution was identified in the three serial histological levels at 200 micrometers from one another. From the comparison between the number of lobules observed and the focus score grade, no direct proportionality between the amount of parenchyma analyzed and the focus score was found. Conclusions: The focus score remained unchanged in the serial sections at different depths.

Key words: Sjögren's Syndrome salivary gland diagnosis.

INTRODUCTION

Sjögren's syndrome (SS) is a chronic inflammatory disease with unknown onset and progress mechanisms, which diffusely involves exocrine glands, and which clinically presents distinctive dysfunctional signs defined as "sicca syndrome" (1-10). The disease mainly affects middle-aged women in a 10:1 ratio (3). No individual SS clinical or laboratory tests exist so far; therefore, the diagnosis is based on the combined evaluation of multiple clinical, serological, functional and morphological parameters, as originally proposed by a group of researchers supported by the European Community, and recently revised by the American-European Consensus Group (11-15).

The detection of chronic inflammatory infiltrates containing >50 lymphocytes (lymphocytic focus) per 4 mm^2 tissue in minor salivary gland biopsies (MSGB) is the diagnostic morphological parameter of SS (11-14, 16).

Based on the presence and number of lymphocytic foci, Daniels and Greenspan formulated a focus score (FS) ranging from 0 to >2, whose diagnostic specificity and sensitivity to SS is detectable in grades >1 and >2 (16).

Although the inflammatory involvement includes all the

exocrine glands, in SS the distribution of lymphocytic infiltrates in single glands is uneven (unifocal, plurifocal), easily leading to an over- or underestimation of the diagnostic FS in a single 4 mm² histological section (17,18). Since the method of biopsy sampling for minor salivary glands is well-established as for size (4 mm²) and number of fragments (one), in recent years the possibility was suggested to increase the tissue area, maximizing the number of lymphocytic foci, and therefore the diagnostic value of the biopsy through serial sections at different standard levels of the same biopsy sample (1,18).

The aim of this study was to examine if an increase in the tissue area of a single minor labial salivary gland biopsy through serial histological sections in patients affected by primary Sjögren's syndrome could facilitate the detection of the diagnostic focus score (grades >1 or >2) of SS.

MATERIAL AND METHODS

From January 2000 to July 2005, we observed 24 labial salivary gland biopsies from patients affected by primary Sjögren's syndrome, diagnosed according to the clinical-laboratory criteria proposed by the American-European Consensus Group (11,14,15).

None of the biopsies were from patients with: history of radiotherapy in the head and neck region, HIV infection, sarcoidosis, amyloidosis, graft-versus-host disease. The age of the patients ranged from 30 to 77 years (average age: 53.5); there were 21 women and 3 men.

- Basic histopathological evaluation

For the histopathological evaluation, each biopsy was fixed in 10% buffered formalin and embedded in paraffin; the approximately 4 µm thick histological section obtained was stained with hematoxylin and eosin. The number of gland lobules, the area of parenchymal section, and the presence and number of lymphocytic foci (focus score) were evaluated for each section. A lymphocytic focus was defined as a group of >50 lymphocytes (16). The focus score (FS) was classified in: FS = 0: no lymphocytic infiltration; FS = 1: less than 1 lymphocytic focus per 4 mm² (0 < FS < 1) (17,18); FS = 2: less than 2 lymphocytic foci per 4 mm² (1 < FS < 2); FS = 3: two or more lymphocytic foci per 4 mm² (FS > 2) (1). All the biopsies obtained (n = 24) were considered valid for histopathological diagnosis, since they contained at least 1 normotrophic gland lobule. The area of the biopsied section was evaluated using a morphometric software (Infometrix Inc.), capable of measuring the area of a surface circumscribed by a continuous line. The biopsies were considered compatible with the Sjögren syndrome diagnosis when the focus score was 2 or 3.

Serial histopathological re-evaluation

The biopsies in paraffin were re-sectioned at depths of 200 and 400 μ m from the original section. The 4 μ m thick serial sections were collected on 2 different slides and dyed with haematoxylin and eosin. Considering that the thickness of a lymphocytic focus including >50 lymphocytes has an

average diameter of 50μ m (1), we considered that the interposition of 200μ m between the 3 serial sections guaranteed that any foci observed at different sections were independent of one another. The serial sections regarding the 3 levels were reviewed by the same oral pathologist, who detected both the total number of foci, and their surface, calculating a cumulative focus score.

- Statistical analysis

The potential correlation between the number of lobules per histological section and the focus score was evaluated through the Pearson correlation test. The focus score distribution at the three serial histological levels at 200 micrometers from one another was examined through the Kolmogorov-Smirnov goodness-of-fit test.

RESULTS

No significant correlation was found between the number of lobules per histological section and the focus score (Pearson correlation 0.363, p= 0.01).

No significant variation in focus score distribution in the three serial histological levels at 200 micrometers from one another was identified (Figs 1-2).

From the comparison between the number of lobules observed and the focus score grade, no direct proportionality between the amount of parenchyma analyzed and the focus score was found (Figs 3-4).

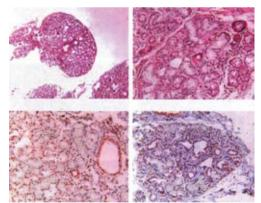

Fig. 1. Focus score grade 1.

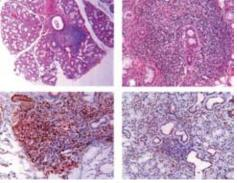

Fig. 2. Focus score grade 2.

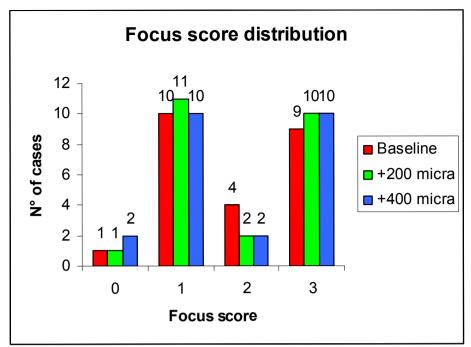

Fig. 3. The comparison between the number of cases observed and the focus score grade.

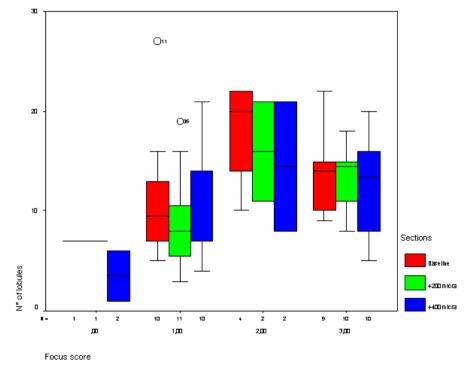

Fig. 4. The comparison between the number of lobules observed and the focus score grade.

DISCUSSION

This study was inspired by the results obtained in recent studies present in the literature, which denied the possibility of reproducing the same focus score in serial sections obtained at different depths in biopsies of minor salivary glands of patients affected by Sjögren's syndrome (1,19). With this method, in fact, significant changes in focus score at various levels were observed, often turning a diagnostic focus score into a non-diagnostic one, and vice versa (1,18).

On this basis, we wanted to investigate literature data reproducibility, as well as the possibility that this focus score variability in the different serial histological sections compared to the basic section, may not depend as much on the increase in the total gland area analyzed, as on the number of lobules in the section. Within a single 4 mm² biopsy, we suggested a minimum of 3 section levels according to the standard procedures concerning the histopathological study of endomyocardial biopsies (20-22), assuming that the distance of 200 μ m prevented the diagnosis of the same lymphocytic focus in several serial sections.

The results of our study were different from those reported in the literature, since the diagnostic focus score (grades 2 and 3) and the non-diagnostic focus score (grades 0 and 1) remained unchanged in the serial sections at different depths (1,10,13,17,18).

In our view, this discrepancy did not derive from a merely statistical problem connected to the moderate number of biopsies (n= 24), and therefore of the serial histological sections analyzed (n= 72), nor from a smaller gland area examined through only 3 serial histological sections for the same 4 mm² biopsy, and therefore with a lower possibility of detecting diagnostic lymphocytic foci.

The comparison between the number of lobules observed and the focus score grade, in fact, showed no direct proportionality between the amount of parenchyma analyzed and the focus score.

We think that the persistence of the same focus score in the various serial histological sections depends on the fact that the presence and the number of diagnostic lymphocytic foci is connected to the stage of the disease.

Therefore, although considering the foci scores 2 and 3 as diagnostic morphological parameters of SS, the presence of both focus score 0 and focus score 1 would not morphologically exclude a diagnosis of SS in the cases in which the disease has been suspected through clinical-laboratory parameters.

REFERENCES

1. Morbini P, Manzo A, Caporali R, Epis O, Villa C, Tinelli C, et al. Multilevel examination of minor salivary gland biopsy for Sjogren's syndrome significantly improves diagnostic performance of AECG classification criteria. Arthritis Res Ther. 2005;7(2):R343-8.

2. Al-Hashimi I. Oral and periodontal status in Sjögren's syndrome. Tex Dent J. 2001 Oct;118(10):932-9.

3. Al-Hashimi I, Khuder S, Haghighat N, Zipp M. Frequency and predictive value of the clinical manifestations in Sjögren's syndrome. J Oral Pathol Med. 2001 Jan;30(1):1-6.

4. Bernacchi E, Bianchi B, Amato L, Giorgini S, Fabbri P, Tavoni A, et al. Xerosis in primary Sjögren syndrome: immunohistochemical and functional investigations. J Dermatol Sci. 2005 Jul;39(1):53-5.

5. Brito-Zerón P, Ramos-Casals M, Nardi N, Cervera R, Yagüe J, Ingelmo M, et al. Circulating monoclonal immunoglobulins in Sjögren syndrome: prevalence and clinical significance in 237 patients. Medicine (Baltimore). 2005 Mar;84(2):90-7.

6. Chai J, Herrmann DN, Stanton M, Barbano RL, Logigian EL. Painful small-fiber neuropathy in Sjogren syndrome. Neurology. 2005 Sep 27;65(6):925-7.

7. De Seze J, Delalande S, Vermersch P. Neurological manifestations in Sjögren syndrome. Rev Med Interne. 2005 Aug;26(8):624-36.

8. Krajka-Lauer J, Mazurkiewicz-Bełdzińska M, Lauer W, Kokot W, Lass P, Czuszyńska Z, et al. Frequency of appearance systemic complications of autoimmunological diseases: primary and secondary Sjögren syndrome. Klin Oczna. 2004;106(3 Suppl):466-8.

9. Ramos-Casals M, Anaya JM, García-Carrasco M, Rosas J, Bové A, Claver G, et al. Cutaneous vasculitis in primary Sjögren syndrome: classification and clinical significance of 52 patients. Medicine (Baltimore). 2004 Mar;83(2):96-106.

10. Soto-Rojas AE, Kraus A. The oral side of Sjögren syndrome. Diagnosis and treatment. A review. Arch Med Res. 2002 Mar-Apr;33(2):95-106.

11. Vitali C, Moutsopoulos HM, Bombardieri S. The European Community Study Group on diagnostic criteria for Sjögren's syndrome. Sensitivity and specificity of tests for ocular and oral involvement in Sjögren's syndrome. Ann Rheum Dis. 1994 Oct;53(10):637-47.

12. Vitali C, Bombardieri S, Moutsopoulos HM, Coll J, Gerli R, Hatron PY, et al. Assessment of the European classification criteria for Sjögren's syndrome in a series of clinically defined cases: results of a prospective multicentre study. The European Study Group on Diagnostic Criteria for Sjögren's Syndrome. Ann Rheum Dis. 1996 Feb;55(2):116-21.

13. Ilić S, Arsić L, Milosavljević I, Strbac M, Tomasević G. Diagnosis of the Mikulicz-Sjogren syndrome using biopsy of the minor salivary glands. Vojnosanit Pregl. 2002 Nov-Dec;59(6):615-20.

14. Kassan SS, Moutsopoulos HM. Clinical manifestations and early diagnosis of Sjögren syndrome. Arch Intern Med. 2004 Jun 28;164(12):1275-84.

15. Vitali C, Bombardieri S, Jonsson R, Moutsopoulos HM, Alexander EL, Carsons SE, et al. Classification criteria for Sjögren's syndrome: a revised version of the European criteria proposed by the American-European Consensus Group. Ann Rheum Dis. 2002 Jun;61(6):554-8.

16. Greenspan JS, Daniels TE, Talal N, Sylvester RA. The histopathology of Sjögren's syndrome in labial salivary gland biopsies. Oral Surg Oral Med Oral Pathol. 1974 Feb;37(2):217-29.

17. Vivino FB, Gala I, Hermann GA. Change in final diagnosis on second evaluation of labial minor salivary gland biopsies. J Rheumatol. 2002 May;29(5):938-44.

18. Al-Hashimi I, Wright JM, Cooley CA, Nunn ME. Reproducibility of biopsy grade in Sjögren's syndrome. J Oral Pathol Med. 2001 Aug;30(7):408-12.

19. García-Carrasco M, Fuentes-Alexandro S, Escárcega RO, Salgado G, Riebeling C, Cervera R. Pathophysiology of Sjögren's syndrome. Arch Med Res. 2006 Nov;37(8):921-32.

20. Arbustini E, Gavazzi A, Pucci A, Dealessi F, Angoli L, Mussini A, et al. Myocarditis and cardiomyopathy: diagnosis by endomyocardial biopsy. G Ital Cardiol. 1987 Feb;17(2):120-6.

21. Carda C, Mosquera-Lloreda N, Salom L, Gomez de Ferraris ME, Peydró A. Structural and functional salivary disorders in type 2 diabetic patients. Med Oral Patol Oral Cir Bucal. 2006 Jul 1;11(4):E309-14.

22. Vered M, Buchner A, Dayan D. A comparative study of age-related changes between palatal and labial salivary glands. Med Oral. 2003 Mar-Apr;8(2):91-6.