Journal section: Oral Surgery Publication Types: Case Reports

# Laser resection of liposarcoma of the hypopharynx

# Kuauhyama Luna-Ortiz<sup>1</sup>, Eunice Campos-Ramos<sup>1</sup>, Tania Carmona-Luna<sup>1</sup>, Alejandro Mohar-Betancourt<sup>2</sup>, Tabare Ferrari-Carballo<sup>3</sup>

<sup>1</sup> Departamento de Cabeza y Cuello

<sup>2</sup> Departamento de Patología

<sup>3</sup> Departamento de Radiología

Instituto Nacional de Cancerología, Tlalpan, México, D.F., Mexico

Correspondence: Department of Head and Neck Surgery Instituto Nacional de Cancerología San Fernando #22 Col. Sección XVI Tlalpan 14080, México D.F., Mexico kuauhyama@starmedia.com

Received: 15/09/2008 Accepted: 08/12/2008 Luna-Ortiz K, Campos-Ramos E, Carmona-Luna T, Mohar-Betancourt A, Ferrari-Carballo T. Laser resection of liposarcoma of the hypopharynx. Med Oral Patol Oral Cir Bucal. 2009 May 1;14 (5):E252-6. http://www.medicinaoral.com/medoralfree01/v14i5/medoralv14i5p252.pdf

Article Number: 5123658850 http://www.medicinaoral.com/ © Medicina Oral S. L. C.I.F. B 96689336 - pISSN 1698-4447 - eISSN: 1698-6946 eMail: medicina@medicinaoral.com Indexed in: -SCI EXPANDED -JOURNAL CITATION REPORTS -Index Medicus / MEDLINE / PubMed -EMBASE, Excerpta Medica -SCOPUS -Indice Médico Español

## Abstract

Liposarcomas represent between 15 and 18% of all sarcomas with the most common site being the extremities and retroperitoneum. Liposarcomas of the head and neck are rare, with an estimated incidence representing 3 to 5.6% of all liposarcomas. Liposarcomas most commonly present in the soft tissues of the neck. Primary liposarcoma of the hypopharynx (piriform sinus) is extremely rare. The symptoms presented are principally dysphagia, dyspnea, dysphonia, airway obstruction and sensation of a foreign body. Treatment of choice is surgery, and the literature describes the performance of lateral pharyngotomy, simple excision and even total laryngectomy. We present the case of a 23-year-old patient who was diagnosed 7 years prior with liposarcoma of the piriform sinus. The patient underwent surgery using a cervical approach. The tumor recurred 4 years postoperatively and the patient was again surgically intervened using the same approach. He presented to our Institute with 3 months evolution of dysphonia. Nasofibrolaryngoscopy and imaging studies were performed. Surgical treatment was decided upon with  $CO_2$  laser using suspension microlaryngoscopy, obtaining excellent results. Some of the advantages of this approach are low morbidity because of the avoidance of performing a tracheostomy, rapid return to oral feeding without necessity of a feeding tube, and reduction in hospitalization days. Disadvantage includes difficulty in evaluating margins.

Key words: Liposarcoma, hypopharynx, piriform sinus, laser resection.

### Introduction

Liposarcomas represent between 15 and 18% of all sarcomas with the most common site being the extremities and retroperitoneum. Liposarcomas in the head and neck region are rare and represent from 3 to 5.6% of all liposarcomas, most commonly presenting in the soft tissues of the neck as the primary site (1). Primary liposarcoma of the hypopharynx (piriform sinus) is extremely rare. Principal symptoms are dysphagia, dyspnea, dysphonia, airway obstruction and sensation of a foreign body (1). Treatment of choice is surgery, and the literature describes the performance of lateral pharyngotomy, simple excision and even total laryngectomy (1).

Histologically, liposarcomas are divided into the four following subtypes: well differentiated, myxoid, round cells and pleomorphic. The well-differentiated subtype is further subdivided into type of lipoma: sclerosing, inflammatory and undifferentiated (2).

Previous studies have demonstrated that liposarcomas of the hypopharynx are well differentiated (1) and more commonly present as polypoid or exophytic tumors. Although they do not metastasize regionally, multiple recurrences are frequent (3).

We present a case of liposarcoma of the hypopharynx treated with resection using suspension laryngoscopy and transoral laser.

### **Case Report**

We report the case of a 23-year-old male whose illness began 7 years prior to his admission to our institution. The patient had a history of surgical resection using the cervical approach for a tumor located on the right side of the hypopharynx. A new resection for recurrence at the primary site had been performed 3 years prior. Histopathological report was myxoid liposarcoma. The patient presented to our clinic in November 2005 due to dysphonia of 3 months evolution without any other symptomatology and with no evidence of airway obstruction. Nasofibrolaryngoscopy was performed, with the finding of a submucous tumor on the right piriform sinus. Magnetic resonance imaging (MRI) was performed (Figure 1). Cervical approach was proposed with possible pharyngectomy; however, the patient rejected this proposal. In March 2006, suspension microlaryngoscopy and laser surgery were performed. Anatomic pathological study reported a  $9.5 \times 8.5$  cm myxoid liposarcoma. Patient's postoperative evolution was unremarkable, with only pain in the oral cavity and edema of the tongue. The patient tolerated a bland diet and fluids on the second postoperative day. No bronchial aspiration was reported and the patient did not require a feeding tube.

MRI at 3 days postsurgery did not demonstrate evidence of tumor, with only edema and soft tissue emphysema (Figure 2). The patient was then scheduled for discharge and was followed-up as an outpatient. One year later the patient was asymptomatic. Nasofibrolaryngoscopy was performed and demonstrated recurrence at the primary site. Control MRI was performed (Figure 3). Surgery was again proposed via cervical approach; however, again the patient refused this option. Again, transoral laser resection was performed by suspension microlaryngoscopy with complete macroscopic resection. Because this was the patient's fourth recurrence, radiotherapy was offered but the patient refused. One year after his fourth resection, the patient is alive without disease.

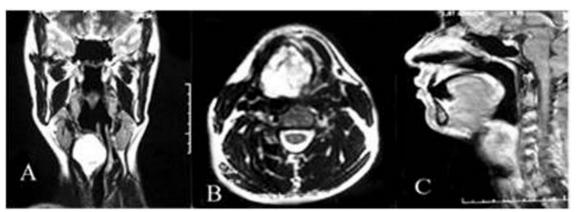

**Fig. 1.** (a) Coronal image (T2) with hyperintense lesion ( $3 \times 3.5 \text{ cm}$ ) on the right side of the hypopharynx with mass effect over the larynx. (b) Axial image (T2) with predominantly hyperintense lobulated contour lesion with heterogeneous component that passes the midline. (c) Postcontrast image on sagittal cut (T1) with heterogeneous highlight of the lesion.

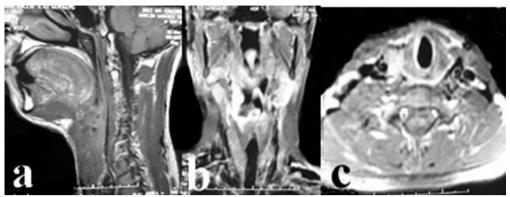

Fig. 2. (a) Sagittal cut image. (b) Coronal cut. (c) Axial (T1) postcontrast where absence of the lesion is identified without evidence of residua.

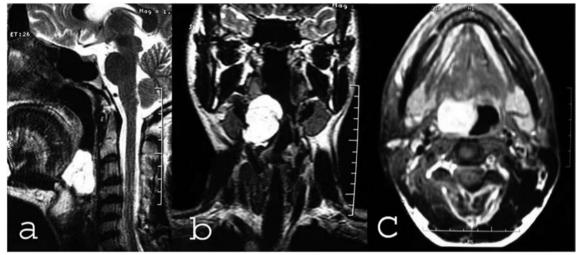

Fig. 3. (a) Sagittal, (b) coronal (T2), and (c) simple axial cut (T1) again identifying the recurring lesion of similar characteristics to the original study.

#### Discussion

Lipomas exclusively of the hypopharynx are rare because until now there have been 12 cases reported in the English-language literature. However, we found two additional cases in the Spanish-language literature (4,5). Incidence of this lipoma shows a male predominance (9:1) as in our case. Median age of patients is between 50 and 70 years (3). The patient presented in this study appears to be the youngest patient reported in the literature. The most common symptoms are dysphagia and dyspnea (1,6). Other associated symptoms are dysphonia and pharyngeal discomfort (1). Symptom duration varies from 3 to 6 months (6). Our patient presented with dysphonia. Despite tumor size, the patient had no airway obstruction because the epiglottis was only medially displaced without involving the front of the larvnx.

Sizes of hypopharyngeal lipoma have been reported to

be from  $2 \times 2$  cm to  $21.5 \times 3$  cm (1). Our patient presented with a lipoma of  $9.5 \times 8.5$  cm. To our knowledge, this is the second largest hypopharyngeal lipoma reported in Mexico. Literature review and tumor characteristics are shown in Table 1. Liposarcomas of the hypopharynx are highly recurrent with very little possibility of regional metastasis. In our patient we were dealing with a second recurrence because normally these types of resections are highly marginal due to the anatomic site where they are localized, independent of the type of surgery performed. However, for more secure margins, total circular pharyngectomies and more complex reconstructions with microvascular free flaps may be required (1). This may demonstrate a significant impact on the patient's quality of life and was the reason that our patient did not accept an open surgical procedure. Average time between excision and recurrence has been reported to be 69 months (2). In our patient, the first recurrence was at 48 months and the second at 36 months.

procedures reported.	
Table 1. Surgical J	

A cherters $\frac{8}{5}$ SymtemsLeadTationLeadTationLeadTationRemeatMonochanMonochan1 $\frac{1}{10}$								
Hold in the stand of the standard in th		Reference	Age/ Sex	Symptoms	Localization	Pathology/Differentia- tion	Treatment	Follow-up
Model     Bost procession     Right prinform sinus     Liposarcoma/Vel     Despring consistant or for antipaction simple cosision       Model     Hours     Pogressive airwork     Right prinform sinus     Liposarcoma/Vel     Right prinform sinus       Model     Pogressive airwork     Right prinform sinus     Liposarcoma/Vel     Right prinform sinus       Model     Pogressive airwork     Right prinform sinus     Liposarcoma/Vel     Right prinform sinus       Model     Pogressive airwork     Right prinform sinus     Liposarcoma/Vel     Right vanit K1 (660)       Model     Simple costision     Right prinform sinus     Liposarcoma/Vel     Right vanit K1 (660)       Model     Right prinform sinus     Liposarcoma/Vel     Right prinform sinus     Pogressive Costing       Model     Sinus     Pogressive dopsint     Liposarcoma/Vel     Right prinform sinus       Model     Right prinform sinus     Liposarcoma/Vel     Right prinform sinus     Pogressive Costing       Model     Right Right mass of costing wills, polypol     Liposarcoma/Vel     Right work K1 (660)       Right Right Right mass of costing wills, polypol     Liposarcoma/Vel     Right will k1 (660)	1		W/09	Airway obstruction (months)	Left piriform sinus (2×2×1 cm)	Liposarcoma/Well	Simple excision, recurrence after 5 years, treated with complete simple excision	DWD at 17 y alter diagnosis due to chronic renal failure
Merging and Hich:     46/M     Progressive airway obstruction     Left printiem situs, sources     Liposarcoma/Weil     Symple secsion, recurrence at 3 years, treated in any not laryngectomy with complete excision       mer(1)     77/M     Dysphagia, smoker     Right prinform situs, smoker     Liposarcoma/Weil     Symple secsion, recurrence at 3 years, treated in any not laryngectomy with complete excision       action     Possphagia, smoker     Right prinform situs, smoker     Liposarcoma/Weil     Impre secsion, preturence at 3 years, treated in any not laryngectomy with complete excision       field     Physical and structure     Edition and structure     Edition and structure     Edition and structure       field     Physical and structure     Edition and structure     Liposarcoma/Weil     Lateral physica and structure       field     Physical and structure     Right prinform situs, by structure     Liposarcoma/Weil     Lateral physical and structure       field     Structure     Right prinform situs, by structure     Liposarcoma/Weil     Lateral physican and structure       field     Structure     Right prinform situs, by structure     Liposarcoma/Weil     Lateral physican and structure       field     Structure     Right prinform situs, by structure     Liposarcoma/Weil			M/65	Dyspnea, dysphagia	Right piriform sinus (5.5×4×3 cm)	Liposarcoma/Well	Urgent tracheotomy following simple excision, recurrence at 6 months and treated with simple complete excision	AWD (25 years)
IncludeT3MDysphagia, smokerRight prinform sinus, tert service and sversion of foreign body in sinus smokerLeft prinform sinus, tert service and sversion of foreign body in sinus smokerLeft prinform sinus, tert service and sversion of foreign body in tert service and sversion of foreign body in bedunculated mass, and "ingerlike" mass, mass for external verwing, and "ingerlike" mass, mass for external verwing, and "ingerlike" mass, mass for external verwing, and "ingerlike" mass, mass for external verwing, mass for external verwing, 		Wenig and Heff-	46/M	Progressive airway obstruction (3 months), smoker	Left piriform sinus, polypoid tumor, sub- mucosal	Liposarcoma/Well	Simple excision, recurrence after 1 year, treated with total laryngectomy + adjuvant RT (6600 rads)	AWD (14 years)
ASystem of foreign bodyLeft priform sinus, podrouelade massLiposatrona WellLateral pharygetomy with complete excisionFFIncreasing dysplagia, at moderpeducelade massLiposatrona WellLateral pharygetomy with complete excisionFFIncreasing dysplagia, at moderPriform sinus, polypoilLiposatrona WellEndoscopic resection, patient refused defini- threat resentant or until 1993FFS1/MIncreasing dysplagia, at massIncreasing dysplagia, at musicPriform sinus, polypoilFFS1/MDysplagia, operasinaLeft priform sinus, polypoilLiposatrona WellEndoscopic resection, patient refused defini- threat mass for external viewing, and undervert excision of tumo with lateralFS1/MDysplagia, operasional dyspenaLeft priform sinus, podurulatedLiposatrona WellEndoscopic resection of tumo with lateralSanz GonzalotS1/MDysplagia, operasive dyspenaRight piriform sinus, tomosLiposatrona WellEndoscopic resection of tumo with lateralMandell et al.90FDysplagia, operasive dyspenaRight piriform sinus, tomosLiposatronaEndoscopic resection of tumo vieb lateralMandell et al.90FDysplagia, operasive dyspenaRight piriform sinus, tomosLiposatronaEndoscopic resection of tumo vieb lateralMandell et al.90FDysplagia, operasive dyspenaRight piriform sinus, tomosLiposatronaEndoscopic resection of tumo vieb lateralMandell et al.90FDysplagia, operasive difficultyRight piriform			M/LL	Dysphagia, smoker	Right piriform sinus	Liposarcoma/Well	Simple excision, recurrence at 3 years, treated with total laryngectomy	AWD (6 years)
Image: frequenciesIncreasing dysphagia; at most precent presention the patient was able to "bring up" a large mass for stream and "fingerfike" massIncreasing dysphagia; at most printion maines, polypoidIncreasing dysphagia; at most presention of terment muntil 193357Mwas able to "bring up" a large mass for stream and "fingerfike" massInform sinus, polypoidLiposarcoma/WellIndocrement current unutil 1933Fahmy et al. (2)51/MSensation of protuberance in throat with occasional dyspepsiaLeft piriform sinus, to presented difficultyLiposarcoma/WellIndocrement current unutil 1933Sanz Gonzalo et al. (4)81/MDysphagia, progressive dyspnasRight piriform sinus, to presentedLiposarcoma/WellIndocrement current unutil 1933Mandell et al. (a)90/FDysphagia, dyspnas, difficultyRight piriform sinus, to progressive dyspnasMyxoid liposarcomaEffective debulking leaving anall stalk origi- to my to myMadell et al. (a)90/FDysphagia, dyspnas, difficultyRight piriform sinus, to myMyxoid liposarcomaEffective debulking leaving and stream definitionMadell et al. (a)90/FDysphagia, dyspnas, difficultyRight piriform sinus, to myLiposarcoma/WellEffective debulking leaving and stream definitionMandell et al. (b)90/FDysphagia, dyspnas, difficultyRight piriform sinus, to myLiposarcoma/WellEffective debulking leaving and stream definitionMandell et al. (b)90/FDysphagia, dyspnas, difficultyRight piriform sinus, to montasLiposarcoma/WellEf			25/M	Sensation of foreign body in pharynx (months), smoker	Left piriform sinus, pedunculated mass	Liposarcoma/Well	Lateral pharyngotomy with complete excision	AWD at 1 y, then lost to follow-up
Fahry et al. (2)51/MBensation of protuberance in throat with occasional dyspepsiaLeft pririform sinus, tiposarcoma/WellEffective debulking leaving a small stalk origi- nating in the left pririform sinus fosas. Excision of the base of the lesion via lateral pharyngo- tonySanz Gonzalo et al. (4)B1/MDysphagia, progressive dyspneaRight pririform sinus, 			57/M	Increasing dysphagia; at most recent presentation the patient was able to "bring up" a large mass for external viewing; nonsmoker	Piriform sinus, polypoid and "fingerlike" mass	Liposarcoma/Well	Endoscopic resection, patient refused defini- tive resection of recurrent tumor until 1993 when he experienced difficulty in breathing and underwent excision of tumor with lateral pharyngotomy	AWD (16 years)
Sanz Gonzalo et81/MDysphagia, progressive dyspneaRight piriform sinus, pedunculatedMyxoid liposarcomaExcision with lateral pharyngotomyal. (4)00/FDysphagia, dyspnea, difficultyRight piriform sinus, (6)Myxoid liposarcomaEndoscopic resection performed 2 years earlier for tumor of the same localization, reported as lipomaMandell et al. (6)90/FDysphagia, dyspnea, difficultyRight piriform sinus, lipomaLiposarcoma/WellEndoscopic resection performed 2 years earlier for tumor of the same localization, reported as lipomaReed and Vick (7) $\gamma M$ Regurgitation of mass towards nonths) with moderate airway obstructionLiposarcoma/WellRight lateral pharyngotomy with complete tumor resection; Trears prior had fibrolipoma (same location)Frey-Schottman and Stiens(8)52/MDysphagia (2 years)Liposarcoma/WellLiposarcoma/WellWambeek and Mendelson(9)60/MDysphagia, weight lossLiposarcoma/WellLiposarcoma/WellWambeek and Mendelson(9)60/MDysphagia, weight lossLiposarcoma/WellNation concurrence 3 years later treated with lateral pharyngotomy and radiotherapy (6000 rads)Wambeek and Mendelson(9)60/MDysphagia, weight lossLeft piriform sinus (1) form sinusSclerosing liposarcomaKest presented Case presented23/MDysphonia (3 months)Right piriform sinus (1) form sinusSclerosing liposarcomaKest presented23/MDysphonia (3 months)Right piriform sinus (1) form sinusSclerosing liposarcomaKest pr	5	Fahmy et al. (2)	51/M	Sensation of protuberance in throat with occasional dyspepsia	Left piriform sinus, pedunculated	Liposarcoma/Well	Effective debulking leaving a small stalk origi- nating in the left piriform sinus fossa. Excision of the base of the lesion via lateral pharyngo- tomy	AWD (2 months)
Mandell et al. (6)Dysphagia, dyspnea, difficulty in secretion management (3 months)Right piriform sinus (6.5 cm in length)Liposarcoma/Well for tumor of the same localization, reported as lipoma(6)months)months)(6.5 cm in length)Liposarcoma/WellEndoscopic resection performed 2 years earlier for tumor of the same localization, reported as lipomaReed and Vick (7) $\gamma M$ Regurgitation of mass towards on al eavity on inclination (2 obstructionLeft piriform sinus, pe- tumor resection; 	ξ	Sanz Gonzalo et al. (4)	81/M	Dysphagia, progressive dyspnea (6 months)	Right piriform sinus, pedunculated	Myxoid liposarcoma	Excision with lateral pharyngotomy	AWD (4 years)
Reed and Vick (7)Regurgitation of mass towards oral cavity on inclination (2 months) with moderate airway obstructionLeft piriform sinus, pe- tumor resection; Ty ears prior had fibrolipoma (same location)(7	4	Mandell et al. (6)	90/F	Dysphagia, dyspnea, difficulty in secretion management (3 months)	Right piriform sinus (6.5 cm in length)	Liposarcoma/Well	Endoscopic resection performed 2 years earlier for tumor of the same localization, reported as lipoma	9 months
Frey-Schottman and Stiens(8)52/MDysphagia (2 years)Piriform sinusLiposarcoma/WellLocal excision, recurrence 3 years later treated with lateral pharyngotomy and radiotherapy (6000 rads)Wambeek and Mendelson(9)60/MDysphagia, weight lossLeft piriform sinusSclerosing liposarcomaRadio- and chemotherapy resection with laser CO <sub>2</sub> (7 and 3 years prior tumor resection, same localization, same histology, right pharyngotomy)	S	Reed and Vick (7)	M/ŷ	Regurgitation of mass towards oral cavity on inclination (2 months) with moderate airway obstruction	Left piriform sinus, pe- dunculated (21.5×3 cm)	Liposarcoma/Well	Right lateral pharyngotomy with complete tumor resection; 17 years prior had fibrolipoma (same location) treated with endoscopic excision	No data
Wambeek and Mendelson(9)60/MDysphagia, weight lossLeft piriform sinusSclerosing liposarcomaRadio- and chemotherapyMendelson(9)23/MDysphonia (3 months)Right piriform sinusMyxoid liposarcomaEndoscopic resection with laser CO2 (7 and 3 years prior tumor resection, same localization, same histology, right pharyngotomy)	9	Frey-Schottman and Stiens(8)	52/M	Dysphagia (2 years)	Piriform sinus	Liposarcoma/Well	Local excision, recurrence 3 years later treated with lateral pharyngotomy and radiotherapy (6000 rads)	AWD (8 years)
Case presented 23/M Dysphonia (3 months) Right piriform sinus Myxoid liposarcoma Endoscopic resection with laser CO <sub>2</sub> (7 and 3 9.5×8.5×2.5 cm   9.5×8.5×2.5 cm 9.5×8.5×2.5 cm same histology, right pharyngotomy)	7	Wambeek and Mendelson(9)	60/M	Dysphagia, weight loss	Left piriform sinus	Sclerosing liposarcoma	Radio- and chemotherapy	AWD (1 year)
	∞	Case presented	23/M	Dysphonia (3 months)	Right piriform sinus 9.5×8.5×2.5 cm	Myxoid liposarcoma	Endoscopic resection with laser $CO_2$ (7 and 3 years prior tumor resection, same localization, same histology, right pharyngotomy)	AWD (5 months) (surgery: 3/27/06)

Treatments vary and seemingly depend on the preference or experience of the surgeon, with the most common procedure being simple excision with lateral pharyngectomy performed cervically. Because our patient decided against another surgical procedure using the cervical approach, suspension microlaryngoscopy and transoral resection were performed with CO<sub>2</sub> laser, as in the majority of the current studies (with the exception of one case performed cervically and one case with CO<sub>2</sub> laser) (Table 1). Advantages of transoral approach with CO<sub>2</sub> laser are low or no morbidity, and patients are able to resume oral feeding within 1 or 2 days. The need for a tracheostomy is avoided and hospitalization days are decreased. Our patient resumed oral feeding on the second day and did not require a tracheostomy. He was discharged on the third postoperative day of both procedures performed in our Institution. With the cervical approach, a greater number of complications may exist such as fistulas, necessity of cervical drains, longer time to resume oral feedings and, therefore, longer hospitalization. One disadvantage of laser surgery is the inability to adequately evaluate surgical margins pathologically due to fragmentation of the tumor. However, this problem will continue to be controversial regarding all laser resections for large tumors (Steiner W, personal communication). However, margins were well evaluated by the surgeon experienced in laser resections. Close surveillance of the patient should be carried out every 3 months. In the case of recurrence, surgical approach would be the same.

The well-differentiated histological type of tumor is the most common in all previous reports (1). The present case is described as a myxoid liposarcoma (which is considered to be a well-differentiated type of liposarcoma because of its good prognosis). Apparently, radiotherapy is not justified in this type of tumor without the histological subtype being of importance. A clear benefit has not been demonstrated in regard to recurrence (1).

#### Conclusions

Management of lesions of the hypopharynx can be performed by transoral laser surgery using suspension microlaryngoscopy. Evaluation of margins continues to be controversial in this type of management; however, these margins can and should be evaluated during surgery. Liposarcomas of the head and neck region are rare, and their management will continue to be controversial due to the low number of cases that currently exist.

#### References

1. Wenig BM, Heffner DK. Liposarcomas of the larynx and hypopharynx: a clinicopathologic study of eight new cases and a review of the literature. Laryngoscope. 1995;105:747-56.

 Fahmy FF, Osborne J, Khalil HS, Rodgers B. Well-differentiated liposarcoma of the hypopharynx. J Laryngol Otol. 1998;112:880-2.
Wenig BM, Weiss SW, Gnepp DR. Laryngeal and hypopharyngeal liposarcoma. A clinicopathologic study of 10 cases with a comparison to soft-tissue counterparts. Am J Surg Pathol. 1990;14:134-41. 4. Sanz Gonzalo JJ, Martínez Molina P, Ribalta Farres MT, Sabater Matadoloharata F, Linggargama of the hunopharuny. Acto Otorring

Matadelabarata F. Liposarcoma of the hypopharynx. Acta Otorrinolaringol Esp. 2002;53:60-3. 5. Almela Cortés R, Moreno Carazo A, Martín Rodríguez L. Laryn-

geal and hypopharyngeal liposarcoma. Report of a case and literature review. An Otorrinolaringol Ibero Am. 2002;29:431-8.

6. Mandell DL, Brandwein MS, Woo P, Som PM, Biller HF, Urken ML. Upper aerodigestive tract liposarcoma: report on four cases and literature review. Laryngoscope. 1999;109:1245-52.

7. Reed JM, Vick EG. Hypopharyngeal liposarcoma. Otolaryngol Head Neck Surg. 1996;114:499-500.

8. Frey-Schottman ML, Stiens R. Liposarkom im Hypopharynxbereich. Arch Ohr Nas Kehlkopf. 1979;223;419-22.

9. Wambeek ND, Mendelson RM. Liposarcoma of the hypopharynx. Australas Radiol. 1996;40:165-8.