doi:10.4317/medoral.20644 http://dx.doi.org/doi:10.4317/medoral.20644

# The mandibular incisive canal and its anatomical relationships: A cone beam computed tomography study

Patrícia Pereira-Maciel<sup>1</sup>, Emerson Tavares-de-Sousa<sup>2</sup>, Marcelo-Augusto Oliveira-Sales<sup>3</sup>

<sup>1</sup> DDS, MSc. School of Dentistry, Federal University of Paraiba, Joao Pessoa-Brazil

<sup>2</sup> DDS, MSc. School of Dentistry, Federal University of Paraiba, Joao Pessoa-Brazil

<sup>3</sup> DDS, MSc, PhD. Department of Clinics and Social Dentistry, School of Dentistry, Federal University of Paraiba, Joao Pessoa-Brazil

Correspondence: Des Aurélio M de Albuquerque Street 230, BL C, Apart 201 Jardim Cidade Universitária, 5 8052-160. João Pessoa/PB/Brazil etsemerson@yahoo.com.br

Received: 29/01/2015 Accepted: 21/05/2015 Pereira-Maciel P, Tavares-de-Sousa E, Oliveira-Sales MA. The mandibular incisive canal and its anatomical relationships: A cone beam computed tomography study. Med Oral Patol Oral Cir Bucal. 2015 Nov 1;20 (6):e723-8.

http://www.medicinaoral.com/medoralfree01/v20i6/medoralv20i6p723.pdf



### Abstract

Background: To avoid postoperative injuries in the interforaminal region, presence of the Mandibular Incisive Canal (MIC), its extension and canal positioning in relation to the cortical bone and alveolar process were investigated by cone beam computed tomography (CBCT).

Material and Methods: One hundred CBCT examinations obtained by means of the i-CAT CBCT imaging system were analyzed in multiple-plane views (axial, panoramic and cross-sectional) and three-dimensional representations were performed using iCAT CBCT software. The MIC was evaluated for its presence, measurement and proximity to the buccal and lingual plates, alveolar process and inferior border of the mandible.

Results: The MIC was visible in all (100%) CBCT images. The mean length of MIC was  $9.8 \pm 3.8$  mm. The distances between the canal and buccal plate, as well as between the canal and lingual plate of the alveolar bone were  $4.62 \pm 1.41$  mm and  $6.25 \pm 2.03$  mm, respectively. The distances from the canal to the alveolar process, and to the inferior border of the mandible were  $10.25 \pm 2.27$  mm and  $7.06 \pm 2.95$  mm, respectively.

Conclusions: Due to the high prevalence of MIC, its variation in length and distance up to the cortical bone, suggested that preoperative radiographic evaluation of the MIC must be carried out case-by-case using CBCT, which could clearly show the three-dimensional structure and adjacent structure of the MIC.

Key words: Diagnosis, anatomy, cross-sectional, tomography.

## Introduction

The mandibular incisor nerve is described as the terminal branches of the inferior alveolar nerve that continues its intraosseous pathway into the mandibular anterior region, and provides innervations to the mandibular anterior teeth and canines (1). Some authors believe that the incisive nerve runs through the intramedullary spaces, and not within a bony canal, therefore, is not commonly detected by conventional radiography (1-3). Furthermore, anatomical studies using advanced imaging have shown strong evidence supporting the existence of the mandibular incisive canal (MIC) (3-9), located mesially to the mental foramen, smaller in diameter and less corticalized than mandibular canal containing the neurovascular bundle. (4-7,10).

During surgical procedures in the mandible, the mental interforaminal region is usually considered "a safe region" with minimal morbidity, however, it can exhibit important risks for anatomical and functional damage (5,11-14). The presence of the MIC is of significant interest, especially in patients who require surgical procedures in this region, including the insertion of endosseous implants, bone harvesting from the mental protuberance, genioplasty in orthognathic surgery, and with or without screw-retained plating after trauma in the anterior mandible (3-7,11,15,16). However, the presence of the MIC should not be underestimated during pre-surgical planning, and may cause postoperative sensory disturbances, edema, hematoma and lack of osseointegration of implants, pulp sensitivity changes, sion and channel positioning in relation to the cortical bone and the alveolar process by cone beam computed tomography (CBCT).

## **Material and Methods**

This retrospective study included 100 randomly selected CBCT scans from patients of a private clinic, in accordance with the inclusion and exclusion criteria proposed (Table 1). All images were taken by the same technologist, following a standardized protocol for patient positioning and exposure parameter setting. This research was approved by the ethics research committee of Lauro Wanderley University Hospital (169/10 CEP/ HULW). The volunteers were included in the study after signing the Informed Consent Form.

The sample was acquired with the i-CAT® Cone-Beam 3D Dental Imaging System (Imaging Sciences International, Hatfield, PA, USA) using default parameters (120 kVp, 23.87 mAs, 6 cm field of view, 0.25 mm voxel size, 40s scan time, high-resolution bone filter). The DICOM data obtained were analyzed with a software program (i-CATVisionTMVisionQ version 1.8.1.10), reconstructed into multiple-plane views (axial, panoramic and cross-sectional views) and three-dimensional representations (Fig. 1).

The course of the mandibular incisive canal (MIC) was located, from the closure of the mental foramen up to obliteration of the MIC. The measurements were completed on cross sections perpendicular to a line parallel to the inferior border of the mandible. The two reference

Inclusion Criteria	Exclusion Criteria
Dentate or edentulous patient	Syndromic patients and patients with congenital disorders
Healthy or medically compromised, but not involving	Patients with history of trauma, pathology to the mandible
the interforaminal region of the mandible.	or surgical intervention in the interforaminal region.
Ages between 18 and 80 years	Patients aged under 18 or over 80 years.
	The reformatted CBCT images, which appear distorted or
	blurred due to patients' movements.

Table 1. Inclusion and exclusion criteria.

such as those that have been described in several reports (2,10,11,14-16).

Detailed preoperative study of the anatomical structures with Cone Beam Computed Tomography (TCCB) is crucial to success of the procedure (11,15), reducing the number of postoperative complications after selective procedures in the symphysis area. Several studies have shown that due to its excellent anatomic resolution, this exam is the best method for obtaining minimally invasive and accurate preoperative incisive canal measurements, because of their reproducibility and high degree of reliability (9,14,15,17,18), and have obtained similar results their anatomical studies (3,5-8,10,19).

Therefore, the aim of the present study was to quantify the presence of the Mandibular Incisive Canal, its extenpoints included the incisive canal and inferior mandibular border. This plane passed through the inferior margin of the orbit and upper margin of each ear canal.

The course of MIC was assessed only in cross-sectional images and only if this structure was definitely visible. All Measurements were performed by two independent observers using the iCAT CBCT software program with a technical accuracy of 0.25mm and a maximum interobserver variability of 0.5mm. In particular, the following measurements were made:

a) After confirmed presence of the MIC, the visible length of the incisive canal, defined as the intrabony continuation of the mandibular canal mesial to the mental foramen was measured, given that the step was 0.25mm;

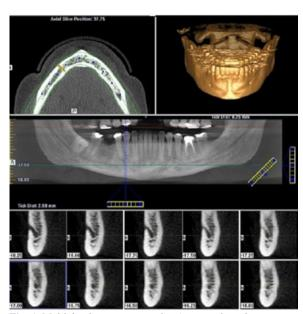

**Fig. 1.** Multiple-plane reconstruction (panoramic and cross-sectional views). The course of the mandibular incisive canal (MIC) was located (A), from the closure of the mental foramen up to obliteration of the MIC (B-K).

b) The distance from the MIC to the tooth apex or alveolar process;

c) The distance from the MIC to the labial bony surface;d) The distance from the MIC to the lingual bony surface and

e) The distance from the MIC Mandibular Border.

The prevalence in percentages was calculated for mandibular incisive canal. The comparison between the mean values was performed with the t-test for paired values (assuming equal and unequal variances). All statistical assessments were considered significant if p< 0.05. The software program used was SPSS for Windows (SPSS Inc., v17.0, Chicago, IL, USA).

## Results

The population consisted of 63 female and 37 male patients, aged between 20 and 80 years, with a mean age of 50.2 years, referred for several clinical reasons. The interexaminer and intraexaminer repeatability was tested and resulted in no statistically significant differences (p > 0.05), indicating reliability.

For all CBCT images examined, it was possible to identify the incisive canal (100% were present bilaterally). The mean length of the incisive canal was  $9.8 \pm 3.8$  mm, no statistically significant difference could be determined between the right and left sides (p = 0.43) or with regard to gender (p = 0.69) as shown in table 2.

Another finding was that the terminal part of the incisive canal showed significantly higher proximity to the buccal plate compared with the lingual plate (p<0.0001). The mean values measured were 4.62 ± 1.41 mm and 6.25 ± 2.03 mm, respectively. The terminal part of the incisive canal was in significantly closer proximity to the alveolar process, compared with the mandible border (p<0.0001), measuring 7.06 ± 2.95 mm and 10.25 ± 2.27 mm, respectively (Table 3).

For measurements of the proximity to the buccal, lingual plate and alveolar process, no statistically significant difference could be determined between the right and left sides or with regard to gender, therefore, the data were analyzed as one unit (p > 0.05). However, when the CBCT images were compared based on gender, the only statistical difference between the images (63 female and 37 male patients) was the measurements of proximity to the mandible border (p < 0.0001). The data indicated that this distance was shorter in females. In male and female patients, the mean values from the terminal part of the canal to the mandibular border was  $11.20 \pm 2.45$  and  $9.69 \pm 1.97$ , respectively, as shown in table 3.

Table 2. Measurement of MIC length.

MIC Length	All (mm) Mean ± SD	Male (mm) Mean ± SD	Female (mm) Mean ± SD	<i>P</i> Value		
All Mean ± SD	$9.74 \pm 3.89$	$9.60 \pm 3.71*$	$9.82 \pm 4.00*$	* .69		
Right ± SD	$9.64 \pm 3.97^{A}$	9.37 ± 3.84**	$9.86 \pm 3.87 **$	**.55		
Left ± SD	$9.84 \pm 3.82^{\text{A}}$	$9.82 \pm 3.97$ ***	9.96 ± 3.62***	***.96		
AA p= .43						

Table 3. Values of the distance of the mandibular incisive canal (MIC) to various landmarks.

	All (mm) Mean ± SD	Male (mm) Mean ± SD	Female (mm) Mean ± SD	<b>P</b> Value
Buccal	$4.62 \pm 1.41$ <sup>A</sup>	$4.64 \pm 1.44*$	$4.61 \pm 1.40*$	*.90
Lingual	$6.25 \pm 2.03^{a}$	6.47±2.13**	6.12±1.96**	**.24
Alveolar process	$7.06 \pm 2.95$ <sup>B</sup>	$7.68 \pm 3.32 ***$	$6.69 \pm 2.66^{***}$	***.02
Mandibular Border	$10,25 \pm 2.27$ <sup>b</sup>	$11.20 \pm 2.45^{****}$	9.69 ±1.97****	****<0.0001

Aa p<0.0001 Bb p<0.0001

# Discussion

Previous studies have investigated the mandibular incisive canal (MIC), but its existence is still widely debated, especially because it is considered an anatomical variation in this interforaminal region (4-8,10,20). This concept is due to the precarious detection of MIC by conventional radiography, a diagnostic method most frequently used up until recent times (5-8,10,21). Studies have reported that panoramic radiographs failed to detect the incisive canal (6,10,17,21-24). Thus, it has been suggested that this deficiency could be attributed to the smaller diameter and corticalization of the MIC, associated with the superposition of images observed in bidimensional radiographs (9,21,22).

Recent studies have reported that the mandibular incisive nerve has been found to be present in normal and atrophic mandibles (3,9,14,24), which justifies the inclusion of scans taken of dentate and partial edentulous patients. In this study was possible to identify the incisive canal in all CBCT scans, in reformatted cross-sectional images shown as a round radiolucent area within the mandibular trabecular bone, surrounded by a radiopaque rim representing the canal walls. These results were comparable with those reported by Al-Ani *et al.* (25).

According to the reports of Al-Ani et al. (25), the MIC was visible in all (100%) CBCT images, also using the original iCAT CBCT software program. Other authors have also found a high prevalence of MIC using CBCT, these with a variable visibility of 83-97.5%. In the study of Sokhn et al. (14), the incisive canal was identified in 97.5% of the images. Sahman et al. (17) reported the MIC was visible in 459 (94.4%) CBCT images. Apostolakis and Brown (26) identified the MIC in 93% of the cases. There was 91% visualization of the MIC by Makis et al. (7), Parnia et al. (20) found the MIC could be detected in 93.7% of the cases, whereas to Pires et al. (8), the canal was present in 83% das CBTC. Jacobs et al. (5) identified the MIC in 93% of spiral CT scans. Huang et al. (27) showed the presence of the MIC 78.75% (63 cases) of the CBCT scans.

The high prevalence of MIC found by means of the CT scan is comparable with direct measurement of cadaveric specimens (3,5-8,10), which can be considered a trusted method for the detection of this canal (5,8,9,14,19,23,25). In addition, Santos *et al.* (18) recently evaluated the reliability and reproducibility of measurements with CBCT, and demonstrated strong agreement between examiners. This could indicate that the methodology can serve as a standard for linear measurement analysis of the mandibular canal topography and adjacent osseous structures, with high accuracy and potential of providing unambiguous information for correct diagnosis.

Differences in the prevalence of this canal have been ob-

served (3,5,7-9,17,20,25), when the canal is too small to be visualized on the CBCT (8), and when different systems have been used for obtaining tomographic images. These differed in sensitivity and slice thickness, because the smaller the voxel size used, the greater will be the detail of the reconstructed image (15). For this study, the voxel size used was 0.25 mm, less than all other studies (3,5,7,8,20,25,26). Another possible reason can be attributed to the fact that the MIC becomes smaller while progressing in the mesial direction to the mental foramen, to the most anterior part of the mandible, when it may be too small to be visualized on CBCT (4,5,8,27,28), but in the present study, it could be identified.

Although there are quantitative differences in the prevalence of MIC found in the literature, all agree that this prevalence is too high (5,7-9,17,20,24-26). Therefore, the concept of "a safe region" during surgical procedures in the interforaminal region should be questioned and a detailed study of the region must be performed during preoperative surgical planning.

For all CBCT images examined, the mean length of the incisive canal for the right side was  $9.64 \pm 3.97$ mm and for the left side was  $9.84 \pm 3.82$ mm. Despite the apparent difference between sides, there was no significant difference (p > 0.05). There was also no significant difference between the genders. Similar lengths were obtained by Rosa et al. (9) and Apostolakis and Brown (26), measuring  $9.11 \pm 3.00$  mm and 8.9 mm, respectively. Pires et al. (8) verified MIC lengths of  $7.1 \pm 4$  mm and  $6.6 \pm 3.7$  mm for the right and left side, respectively. Another finding was that the MIC is in closer proximity to the buccal plate  $(4.62 \pm 1.41 \text{ mm})$  and alveolar process  $(7.06 \pm 2.95)$ , which is in agreement with other study (10). Although a tendency of MIC to approach the border of the mandibular and lingual wall has been noted, Apostolakis and Brown (26) and Rosa et al. (9) reported that MIC was also nearer to the buccal plate and alveolar process in its closest position, which is in agreement with the present investigation. Moreover, Rosa et al. (9) showed a downward path in only 51.3% of CBCT images. Furthermore, Huang et al. (27) observed that the mean diameter of MIC was 1.21 mm +/- 0.29 mm.

As regards gender, there was no significant difference when comparing the proximity of the MIC to the buccal and lingual walls and alveolar process, but the distance from MIC to the mandibular border was significantly lower for women than for men (p<0.0001). Al-Ani *et al.* (25) found that gender significantly affected all median distances and not only that of the mandibular border. This finding can be attributed to intrinsic differences existent in the bone structure of men and women. As women have a mandible smaller in dimension than that of men, if the MIC remained in the same position relative to the alveolar process for both genders, it would be closer to the edge of the mandible in women. However, the authors, did not measure the jaw size and jaw relationship to determine whether there really is a correlation (25).

Although the distances of the MIC from the bone plate seem to obey a pattern, the surgeon must be aware of the variable range of distribution of the MIC, as shown by Mraiwa *et al.* (6), Apostolakis & Brown (26) and Sokhn *et al.* (14), so that previously established default values may pose the risk of injury. The clinical significance of this study lies in the mapping of the incisive canal and its anatomical proximity during surgical procedures in order to avoid potential injury to the incisive mandibular nerve, a purpose safely achieved with the use of CBTC. Therefore, in order to determine the appropriate location of the MIC for each individual, this should be

investigated on a case-by-case basis (2,8,14,20,25,26). In conclusion, there is a high prevalence of the MIC for all CBCT images, with significant proximity of the terminal part of the incisive canal with to the buccal plate and the alveolar process. No statistically significant difference could be determined between the right and left sides or with regard to gender. The variation in length and distance up to the cortical bone suggested that preoperative radiographic evaluation of the MIC should be carried out case-by-case, using CBCT, which could clearly show the three-dimensional structure and adjacent structure of the MIC.

#### References

1. Polland KE, Munro S, Reford G, Lockhart A, Logan G, Brocklebank L, et al. The Mandibular Canal of the Edentulous Jaw. Clinical Anatomy. 2001;14:445-52.

2. De Andrade E, Otomo-Corgel J, Pucher J, Ranganath KA, St George N. The intraosseous course of the mandibular incisive nerve in the mandibular symphysis. The International Journal of Periodontics and Restorative Dentistry. 2001;21:591-7.

3. Uchida Y, Noguchi N, Goto M, Yamashita Y, Hanihara T, Takamori H, et al. Measurement of anterior loop length for the mandibular canal and diameter of the mandibular incisive canal to avoid nerve damage when installing endosseous implants in the interforaminal region: Second attempt introducing cone beam computed tomography. Journal of Oral and Maxillofacial Surgery. 2009;67:744-50.

4. Tepper G, Hofschneider UB, Gahleitner A, Ulm C. Computed tomographic diagnosis and localization of bone canals in the mandibular interforaminal regions for prevention of bleeding complications during implant surgery. The International Journal of Oral & Maxillofacial Implants. 2001;16:68-72.

5. Jacobs R, Mraiwa N, vanSteenberghe D, Gijbels F, Quirynen M. Appearance, location, course, and morphology of the mandibular incisive canal: an assessment on spiral CT scan. Dentomaxillofacial Radiology. 2002;31:322-7.

6. Mraiwa N, Jacobs R, Moerman P, Lambrichts I, vanSteenberghe D, Quirynen M. Presence and course of the incisive canal in the human mandibular interforaminal region: two-dimensional imaging versus anatomical observations. Surgical and Radiologic Anatomy. 2003;25:416-23.

7. Makris N, Stamatakis H, Syriopoulos K, Tsiklakis K, Van derStelt PF. Evaluation of the visibility and the course of the mandibular incisive canal and the lingual foramen using cone-beam computed tomography. Clinical Oral Implants Research. 2010;21: 766-71. 8. Pires CA, Bissada NF, Becker JJ, Kanawati A, Landers MA. Mandibular Incisive Canal: Cone Beam Computed Tomography. Clinical Implant Dentistry and Related Research. 2012;14:67-73.

9. Rosa MB, Sotto-Maior BS, Machado VC, Francischone CE. Retrospective study of the anterior loop of the inferior alveolar nerve and the incisive canal using cone beam computed tomography. The International Journal of Oral & Maxillofacial Implants. 2013;28:388-92.

10. Mardinger O, Chaushu G, Arensburg B, Taicher S, Kaffe I. Anatomic and radiologic course of the mandibular incisive canal. Surgical and Radiologic Anatomy. 2000;22:157-61.

11. Kütük N, Demirbaz AE, Gönen ZB, Topan C, Kiliç E, Etö OA, et al. Anterior Mandibular Zone Safe for Implants. The Journal of Craniofacial Surgery. 2013;24: e405-8.

12. Wismeijer D, van Waas MA, Vermeeren JI, Kalk W. Patients' perception of sensory disturbances of the mental nerve before and after implant surgery: a prospective study of 110 patients. Br J Oral Maxillofac Surg. 1997;35:254-9.

13. Apostolakis D, Brown JE. The anterior loop of the inferior alveolar nerve: prevalence, measurement of its length and a recommendation for interforaminal implant installation based on cone beam CT imaging. Clinical Oral Implants Research. 2012;23:1022-30.

14. Sokhn S, Nasseh I, Noujeim M. Using cone beam computed tomography to determine safe regions for implant placement. General Dentistry. 2011;59:e72-7.

15. Von Arx T, Häfliger J, Chappuis V. Neurosensory disturbances following bone harvesting in the symphysis: a prospective clinical study. Clinical Oral Implants Research. 2005;16:432-9.

16. Oliveira-Santos C, Souza PHC, Berti-Couto AS, Stinkens L, Moyaert K, Rubira-Bullen IRF, et al. Assessment of variations of the mandibular canal through cone beam computed tomography. Clinical Oral Investigations. 2012;16:387-93.

17. Sahman H, Sekerci AE, Sisman Y, Payveren M. Assessment of the visibility and characteristics of the mandibular incisive canal: cone beam computed tomography versus panoramic radiography. The International Journal of Oral and Maxillofacial Implants. 2014;29:71-8.

18. Santos T, Gomes AA, Melo DG, Melo AR, Cavalcante JR, Araújo LG, et al. Evaluation of reliability and reproducibility of linear measurements of cone-beam-computed tomography. Indian Journal of Dental Research. 2012;23:473-8.

19. Kamburoglu K, Kılıç C, Özen T, Yüksel SP. Measurements of mandibular canal region obtained by conebeam computed tomography: a cadaveric study. Oral Surgery, Oral Medicine, Oral Pathology, Oral Radiology, and Endodontology. 2009;107:e34-42.

20. Parnia F, Moslehifard E, Hafezeqoran A, Mahboub F, Mojaver-Kahnamoui H. Characteristics of anatomical landmarks in the mandibular interforaminal region: A cone-beam computed tomography study. Medicina Oral Patologia Oral y Cirugia Bucal. 2012;17:e420-5.

21. Romanos GE, Papadimitriou DEV, Royer K, Stefanova-Stephens N, Salwan R, Malmström H, et al. The presence of the mandibular incisive canal: A panoramic radiographic examination. Implant Dentistry. 2012;21:202-6.

22. Jacobs R, Mraiwa N, vanSteenberghe D, Sanderink G, Quirynen M. Appearance of the mandibular incisive canal on panoramic radiographs. Surgical and Radiologic Anatomy. 2004;26:329-33.

23.Kütük N, Demirbaş AE, Gönen ZB, Topan C, Kiliç E, Etöz OA, et al. Anterior mandibular zone safe for implants. J Craniofac Surg. 2013;24:e405-8.

24. Cantekin K, Sekerci AE, Miloglu O, Buyuk SK. Identification of the mandibular landmarks in a pediatric population. Medicina Oral, Patologia Oral y Cirugia Bucal. 2013;19:e136-41.

25. Al-Ani O, Nambiar P, Ha KO, Ngeow WC. Safe zone for bone harvesting from the interforaminal region of the mandible. Clin Oral Implants Res. 2013;24 Suppl A100:115-21.

26. Apostolakis D, Brown JE. The dimensions of the mandibular incisive canal and its spatial relationship to various anatomical landmarks of the mandible: a study using cone beam computed tomography. The International Journal of Oral & Maxillofacial Implants. 2013;28:117-24.

27. Huang H, Liu P, Li X, Pei Z, Yang X, Bai S, et al. Mandibular incisive canal by cone beam CT. Hua Xi Kou Qiang Yi Xue Za Zhi. 2013;31:479-82.

28. Uchida Y, Yamashita Y, Goto M, Hanihara T. Measurement of anterior loop length for the mandibular canal and diameter of the mandibular incisive canal to avoid nerve damage when installing endosseous implants in the interforaminal region. Journal of Oral and Maxillofacial Surgery. 2007;67:744-50.