Journal section: Oral Medicine and Pathology Publication Types: Review

doi:10.4317/medoral.22213 https://dx.doi.org/doi:10.4317/medoral.22213

Chronic ulcerative stomatitis: A systematic review of the clinical and microscopic features

Túlio Morandin Ferrisse, Daphine Caxias Travassos, Audrey Foster Lefort Rocha, Elaine Maria Sgavioli Massucato, Andreia Bufalino

Oral Medicine, Department of Diagnosis and Surgery, São Paulo State University (Unesp), School of Dentistry, Araraquara, São Paulo, Brazil

Correspondence: Department of Diagnosis and Surgery Univ Estadual Paulista (UNESP) CEP 14801-903, Araraquara, São Paulo, Brazil andreiabufalino17@gmail.com

Received: 01/01/2018 Accepted: 10/05/2018

Ferrisse TM, Travassos DC, Rocha AFL, Massucato EMS, Bufalino A. Chronic ulcerative stomatitis: A systematic review of the clinical and microscopic features. Med Oral Patol Oral Cir Bucal. 2019 Nov 1;24 (6):e698-703.

http://www.medicinaoral.com/pubmed/medoralv24_i6_p698.pdf

Article Number:22213 http://www.medicinaoral.com/
© Medicina Oral S. L. C.I.F. B 96689336 - pISSN 1698-4447 - eISSN: 1698-6946
eMail: medicina@medicinaoral.com
Indexed in:
Science Citation Index Expanded
Journal Citation Reports
Index Medicus, MEDLINE, PubMed
Scopus, Embase and Emcare
Indice Médico Español

Abstract

Background: the purpose of this study was to perform a systematic review regarding clinical and histopathological characteristics, immunopathological findings, and treatment for chronic ulcerative stomatitis (CUS).

Material and Methods: articles in English, published from January 1962 up to November 2017, assessing clinical and immunological features, treatment, and follow-up of patientes with CUS, were retrieved from three databases (PubMed, Cochrane Library and SCOPUS). A manual literature search was also conducted. A total of 12 studies met inclusion criteria, therefore, were analyzed in this review.

Results: CUS shares similiar clinical and microscopic features to those found in oral lichen planus (OLP) and oral lichenoid lesions (OLL). Hence, direct immunofluorescence (DIF) is indispensable to define a final diagnosis. Due to the poor sample availability in the current literature, it is not possible to accurately confirm the prevalence and features of CUS.

Conclusion: in order to better evaluate this condition's findings, further studies with a greater amount of similar immune-mediated diseases should be performed.

Key words: Chronic ulcerative stomatitis, immune-mediated diseases, immunofluorescence, lichen planus.

Introduction

Chronic ulcerative stomatitis (CUS) is a poorly understood chronic condition that causes painful, exacerbating, and remitting ulcerations, particularly in oral mucous membranes (1). To the best of our knowledge, there are only few cases of CUS reported in the English-language literature. Since this condition may be confounded with other autoimmune diseases, especially oral lichen planus (OLP), it is likely that many cases are misdiagnosed (2,3). Histopathologic findings are non-specific. However, suggestive features include atrophic, parakeratinized and stratified squamous epithelium, lichenoid inflammatory cell infiltrates, basal cell degeneration, and cytoid bodies (1). Moreover, direct immunofluorescence (DIF) of lesional and perilesional specimens shows the presence of autoantibodies with a stratified epithelial specific-antinuclear antibody (SES-ANA) pattern (4). These autoantibodies target an antigen, deltaNp63alpha, which is a nuclear protein normally present in the basal and parabasal cells of stratified squamous epithelia (5,6). Distinctively from other immunologically mediated conditions, such as OLP, mucous membrane pemphigoid, pemphigus vulgaris, linear IgA disease, and lichenoid drug reaction (6,7), CUS does not show a good response to corticosteroids when compared to other treatments, as hydroxychloroquine (2). Hence, an accurate diagnosis is extremely important to establish an appropriate management (8).

Currently, no study has systematically evaluated the clinical and histopathological characteristics and the immunofluorescence pattern of CUS. Thus, the aim of the present study is to provide an overview of the abovementioned features observed in CUS. This research followed the Preferred Reporting Items for Systematic Reviews and Meta-Analyses (PRISMA) checklist (9). The PRISMA statement consists of a 27-item checklist and a four-phase flow diagram.

Material and Methods

- Eligibility criteria

The research question was based on the "PVO" strategy for systematic exploratory review. P stands for the population, context and/or problem situation, V for the variables, and O for the desirable or undesirable outcomes. This study aimed to answer the following focused question: Do clinical, histopathological, and immunopathological features of CUS overlap with other autoimmune disorders characteristics?

Inclusion criteria for our systematic review were (i) studies describing clinical, histopathological, and immunopathological findings in oral chronic ulcerative stomatitis patients; (ii) cases reports, case series and cross-sectional studies; and (iii) articles published in English. Criteria for excluding studies were (i) experimental analysis conducted in animals or in vitro models; (ii) reviews articles, letters, personal opinions, book chapters, or conference abstracts; (iii) articles published by the same authors or groups with duplicate patient data; and (iv) studies in which patients had associated systemic disorders (e.g., Sjögren's syndrome and systemic lupus erythematosus).

- Search strategy

Two independent examiners conducted an electronic search in the PubMed/MEDLINE, Cochrane Library and SCOPUS databases for articles published between January 1962 and November 2017.

The following search terms and combinations were used: "oral chronic ulcerative stomatitis" and "chronic ulcerative stomatitis". In addition, a handsearching was conducted through the journals Oral Diseases, Head & Neck Pathology, International Journal of Maxillofacial Surgery, Journal of Dental Research, and Oral Surgery, Oral Medicine, Oral Pathology, Oral Radiology.

Based on the studies titles and abstracts, two independent researchers selected and classified the articles as included or excluded in the review. The Mendeley Reference Manager Software[®] was used to delete duplicate articles. Data was extracted from the selected articles, and an independent researcher guided the development of this review. Studies were analyzed and discussed. Any possible disagreements during the process were solved before proceeding to the next steps.

- Data extraction and analysis

The following data was extracted from the studies: (a) demographic data (age, gender and ethnicity); (b) number of investigated patients; (c) detailed clinical descriptions of oral lesions (oral sites, signs and symptoms); (d) description of histophatological characteristics; (e) description of immunopathological characteristics; (f) treatment choice, and (g) follow-up duration. The Level of Evidence (LoE) for each study was determined according to the guidelines of the Oxford University Centre for Evidence-based Medicine (10).

Results

- Search results

The article selection process is summarized in the flow diagram presented in Fig. 1. Initial electronic search yielded 444 articles. 108 duplicate articles were excluded, therefore, 336 papers remained in the study.

After title and abstract screening, 306 articles were excluded. A total of 30 articles were eligible for full-text evaluation. Subsequently to full-text evaluation, 12 articles were included for qualitative analysis (1,2,4,11-19). Two studies were a cross-sectional, five were case-series and five were case reports. Inter-examiner agreement test (kappa statistic) was applied. For the PubMed/

Medline, Cochrane Library and SCOPUS databases, assessment was 100% ($\kappa = 1$). For handsearching, the test was also 100% ($\kappa = 1$). Characteristics of included studies and their LoE are summarized in Table 1.

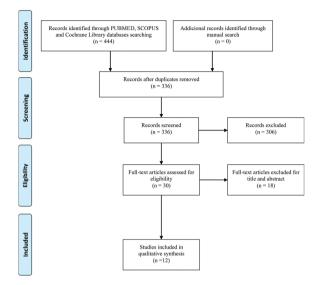

Fig. 1: Flow diagram for study selection; 12 studies were identified for analysis (as adapted from the PRISMA statement).

Selected studies reported 32 patients with CUS. Four articles were excluded from the systematic review owing to the lack of sufficient details regarding clinical presentation, microscopic features or treatment in relation to individual subjects (3,7,8,20). Additionally, three patients were excluded, as they presented Sjögren's syndrome (2,6) or systemic lupus erythematosus (19) associated with CUS.

- Synthesis of results

The systematic review showed that CUS affects patients at an average age of 57 years (range 36-81 years), with a strong female predilection (30 women and 2 men). The majority of studies have European origin; consequently, 75% of CUS patients were white. Simultaneous oral and skin lesions were observed in 18.7% of the cases. Involvement of multiple oral sites was reported in nearly 78% cases, mostly affecting areas that included buccal mucosa, tongue, and gingiva. Bilateral presentation was observed in four cases. The condition generally presents as a symptomatic erosive or ulcerative lesion with subtle white reticular striations. Nonetheless, a pure erosive and ulcerative stomatitis may occur. Patients usually suffer from varying degrees of discomfort including pain, dry mouth, and irritation. A summary of the clinical findings obtained in the included studies is shown in Table 2.

Study	Year	Study type	Number of pa- tients	Gender (F/M)	Ethnic- ity	Average age (years)	Diagnostic method	Treatment	Follow- up (aver- age)	Evi- dence level*	
Jaremko <i>et al.</i> ⁴	1990	Case-series	4	4/0	1B/3W	73	HE; DIF; IIF; SS	Hy; Ct; At; ATB	ND	IV	
Beutner et al. ¹¹	1991	Case-series	4	3/1	4W	54	DIF; IIF	Hy; Ct	2 weeks	IV	
Church et al. ¹²	1992	Case report	1	1/0	W	71	HE; DIF; IIF	E; DIF; IIF Ct		IV	
Lewis et al. ¹³	1996	Case report	1	1/0	W	73	HE; DIF, IIF	Ну	2 ¹ / ₂ years	2 ¹ / ₂ years IV	
Wörle <i>et al.</i> ¹⁴	1997	Case report	1	1/0	ND	40	HE; DIF; IIF; SS	Hy; Ct; ATB; DDS	5 months	IV	
Solomon <i>et al.</i> ¹	2003	Case-series	3	3/0	3W	54	HE; DIF; IIF Hy; Ct		2 months	IV	
Islam <i>et al</i> . ²	2007	Case-series	3	3/0	3W	67	HE; DIF	Hy; Ct	5 months	IV	
Rinaggio <i>et al.</i> ¹⁵	2007	Cross-sec- tional	1	1/0	ND	36	HE; DIF	ND	ND	III b	
Fourie <i>et al</i> . ¹⁶	2011	Case report	1	1/0	ND	42	HE; DIF; IIF	Ну; СуА	6 months	IV	
Jacyk <i>et al</i> . ¹⁷	2012	Case report	1	1/0	W	43	HE; DIF	Ну; СуА	2 months	IV	
Qari <i>et al.</i> ¹⁸	2015	Case-series	10	9/1	8W/2ND	56	HE; DIF	Ct	2 years	IV	
Alshagroud <i>et al</i> . ¹⁹	2017	Cross-sec- tional	2	2/0	ND	59	HE;DIF;SS	ND	ND	III b	

 Table 1: Summary of the 12 included studies characteristics.

ND: Not documented; F: Female; M: Male; B:black; W: white; HE: Routine HE-stained; DIF: Direct immunofluorescence; IIF: Indirect immunofluorescence; SS: Serum studies; Hy: hydroxychloroquine; Ct: topical corticosteroid; At: topical antihistamine; ATB: topical antibiotic; DDS: diaminodiphenyl sulfone and CyA: Cyclosporin A.

*OxfordUniversity Center for Evidence-based Medicine levels of Evidence Working Group

Table 2: Summary of clinica	I findings in 32 cases.
-----------------------------	-------------------------

Findings	Frequency N (%)	Comments
Age		
Mean (±SD)	57 (±13.9)	Age range 36 - 81 years
Gender		
Female	30 (93,8)	
Male	2 (6.2)	
Ethnicity		
White	24 (75)	The majority of
Non-White	1 (3.1)	studies have Euro-
ND	7 (21.9)	pean origin
Lesions		
Oral	26 (81.2)	
Oral + Skin	6 (18,7)	
No. of affected oral sites		
One	5 (15.6)	
Two or more	25 (78.1)	
ND	2 (6.2)	
Oral location		İ
Buccal mucosa	23(71.9)	Bilateral presenta-
Gingiva	21 (65.6)	tion was observed
Tongue	21 (65.6)	in four cases and 28 were not document-
Palate	3(9.4)	ed as bilateral or
Labial mucosa	1 (3.1)	symmetrical lesions
Floor of mouth	1 (3.1)	1
ND	2(6.2)	1
Presentation		
Plaque + Ero- sive	10 (31.2)	
Plaque + Ulce- rative	8 (25)	
Erosive	6 (18.7)	
Ulcerative	2 (6.2)]
Erosive + Ul- cerative	2 (6.2)	
Erosive + Ulce- rative + Blister	1 (3.1)	
ND	3 (9.4)	1
Symptoms		1
Yes	22 (68.7)	Main symptoms
No	8 (25)	included pain, dry
ND	2(6.3)	mouth, and irritation

SD: Standard Deviation; ND: Not documented

Light microscopic features in some CUS cases are reported to be indistinguishable from OLP or to show oral lichenoid lesions (OLL) features, sometimes it is also described as a nonspecific ulcer. In our systematic review, according to a set of modified World Health Organization (WHO)'s diagnostic criteria for OLP and OLF (21), 13 cases met the microscopic criteria of OLP, while 17 cases displayed as OLL. In all cases, histopathological diagnosis of CUS was reached through DIF. DIF in lesional and perilesional oral mucosal specimens revealed a finely speckled granular pattern of IgG deposition, which is normally expressed in basal cell nuclei of stratified squamous epithelia. In addition, we observed that 18 cases (56%) showed a lichenoid fibrin deposits pattern. Moreover, the DIF for anti-human IgA, IgM and C3 were only positive in 20%, 0% and 0% cases of CUS, respectively. The DIF outcomes for the 32 evaluated patients are summarized in Table 3.

Hydroxychloroquine was found to be the drug of choice in limiting the disease. Patients remained asymptomatic for a long time after its usage. Most reports state that in spite of the discontinuation of hydroxychloroquine therapy, the majority of patients stayed in remission or had a disease-free status. Dose adjustments relative to body weight, severity, and extent of involvement are of great importance, although there is a recommended starting daily dose of 200 mg, to a maximum of 800 mg (2,22).

Discussion

CUS was first reported as a unique entity with excellent response to hydroxychloroquine (4). This entity has been known as a chronic ulcerative lesion associated with a stratified epithelium-specific antinuclear antibody (SES-ANA) that reacts predominantly with the epithelium's basal layer (4). Many groups have described cases or series-reports of oral chronical ulcerations lesions with SES-ANA immunologic pattern (1-4,6,7,11-20). However, the small number of reports does not allow the establishment of the real prevalence and features of CUS. This is probably related to many cases that are actually undiagnosed. To the best of our knowledge, the present systematic review is the first to assess the clinical, microscopic and immunological characteristics, and therapeutic outcomes systematically.

The present results indicate that CUS is most common in white women in the fifth decade of life. The exclusive oral cavity involvement occurred in 81.2% of the cases. Nevertheless, skin or other mucous membranes may be involved as well. The condition has been reported as progressive painful erythematous gingival lesions, with large, tender erosions, ulcerations, and vesicle formation, raising a clinical suspicion of erosive lichen planus. Here, we show that CUS often presents as a symptomatic erosive or ulcerative lesion with subtle white reticular striae. Main symptoms include pain, dry

		Nuclear reactions						Basement membrane zone						
Study		IgG	IgA	IgM	Pattern	1	IgG	IgA	IgM	Fibrin	C3			
Jaremko <i>et al.</i> ⁴	#1	+	+	-	Speckled	1	-	-	-	+	-			
	#2	+	+	-	Speckled	1	-	-	-	+	-			
	#3	+	-	-	Speckled	1	-	-	-	+	-			
	#4	+	-	-	Speckled	1	-	-	-	+	-			
Beutner <i>et al.</i> ¹¹	#5	+	ND	ND	Speckled	1	-	ND	ND	ND	ND			
	#6	+	ND	ND	Speckled	1	-	ND	ND	ND	ND			
	#7	+	ND	ND	Speckled	1	-	ND	ND	ND	ND			
	#8	+	ND	ND	Speckled	1	-	ND	ND	ND	ND			
Church et al. ¹²	#9	+	ND	ND	Speckled	1	-	ND	ND	+	ND			
Lewis et al. ¹²	#10	+	ND	ND	Speckled]	-	ND	ND	+	ND			
Wörle <i>et al</i> . ¹⁴	#11	+	+	ND	Speckled	1	-	-	ND	ND	ND			
Solomon <i>et al</i> . ¹	#12	+	-	-	Speckled	1	-	-	-	ND	ND			
	#13	+	+	-	Speckled	1	-	-	-	ND	ND			
	#14	+	-	-	Speckled	1	-	-	-	ND	ND			
Islam <i>et al</i> . ²	#15	+	-	-	Speckled	1	-	-	-	+	-			
	#16	+	-	-	Speckled	1	-	-	-	-	-			
	#17	+	-	-	Speckled	1	-	-	-	-	-			
Rinaggio et al.15	#18	+	-	-	ND	1	-	-	-	+	ND			
Fourie et al.16	#19	+	+	ND	Speckled]	-	-	ND	ND	ND			
Jacyk et al.17	#20	+	+	ND	ND	1	ND	ND	ND	ND	ND			
Qari <i>et al.</i> ¹⁸	#21	+	-	-	Speckled	1	ND	+	+	+	ND			
	#22	+	-	-	Speckled	1	ND	+	+	+	ND			
	#23	+	-	-	Speckled	1	ND	+	+	+	ND			
	#24	+	-	-	Speckled]	ND	+	+	+	ND			
	#25	+	-	-	Speckled	1	ND	+	+	+	ND			
	#26	+	-	-	Speckled	1	ND	+	+	+	ND			
	#27	+	-	-	Speckled]	ND	+	+	+	ND			
	#28	+	-	-	Speckled]	ND	+	+	+	ND			
	#29	+	-	-	Speckled]	ND	+	+	+	ND			
	#30	+	-	-	Speckled]	ND	+	+	+	ND			
Alshagroud et al ¹⁹	#31	+	-	-	Speckled]	ND	ND	ND	ND	ND			
-	#32	+	-	-	Speckled	1	ND	ND	ND	ND	ND			

Table 3: Summary of immunofluorescence findings in 32 cases.

ND: Not documented; +: Positive; -: Negative

mouth, and irritation. Other symptoms are nervousness, fatigue, inability to eat, inability to drink hot or cold drinks, weight loss, and sleeplessness (1,2,4,11-14,16). CUS often shares some clinical and histopathological features with OLP, lichenoid stomatitis, mucous membrane pemphigoid, dermatitis herpetiformis, linear IgA disease, pemphigus vulgaris, erythema multiforme, pyostomatitis vegetans, and epidermolysis bullosa acquisita (7). Our results showed that DIF in lesional and perilesional oral mucosal specimens is indispensable to establish the differential diagnosis of CUS. The finely speckled granular pattern of IgG deposition in basal cell nuclei of stratified squamous epithelia and a lichenoid fibrin deposits pattern were the most accurate and reliable features to address the lesion as being CUS. Nonetheless, experienced laboratory technicians are mandatory to conduct DIF, a high cost test. Otherwise limiting its performance. As a result, many oral ulcerative conditions, including CUS, are empirically treated without an accurate diagnosis (2).

Recently, a group proposed the development of Enzyme-linked Immunosorbent Assay (ELISA) for the detection of IgG antibodies to the N-terminal immunogenic portion of DNp63a (DNp63) in a cohort of CUS sera (8). However, the lack of a greater number of positive controls was an important limitation in this study. Therefore, future studies are needed to better understand these findings.

The results of this systematic review showed that severe cases of CUS seem to be controlled with the use of hydroxychloroquine sulfate (1,2,4,11,13,14,16,17,22). Important to notice, hydroxychloroquine must be carefully administered due to its side effects, such as retinopathy, toxic psychosis, neuropathy, agranulocytosis, and aplas-

tic anemia, which may lead to treatment discontinuation (13). Neuromuscular and hematologic complications are usually reversible, whereas retinal are not. In this manner, close follow-up of patients who take hydroxychloroquine is required (12). Alternatively, chloroquanidine, which has a high therapeutic index and appears to be well tolerated, may become the drug of choice to treat this condition. Furthermore, less severe cases can be controlled by selected topical corticosteroids, although lesions tend to recur (1,2,4,11,12,14,18).

Interestingly, in an analysis of 42 OLP cases, derived from a previous published single-center, randomized, controlled, single-blind study, which had different responses to two types of treatment (topical corticosteroid or laser phototherapy), high levels of acetyl-histone H3 at lys9 (H3K9ac) were intrinsic related to failure in responding to the proposed treatment or to disease recurrence shortly after therapy. Furthermore, presence of DNA double-strand breaks (DSBs), demonstrated by accumulation of yH2AX histones, were also found in those highlighted cases, indicating genomic instability and poor response to treatment (23). Since OLP is similar to other oral immunological disorders, as CUS, it would be possible that these histones modifications, if found in CUS cases, could explain the disorder's inadequate response to corticosteroid therapy.

References

1. Solomon LW, Aguierre A, Neiders M, Costales-Spindler A, Jividen GJ Jr., Zwick MG, et al. Chronic ulcerative stomatitis: clinical, histological and immunopathologic findings. Oral Surg Oral Med Oral Pathol Oral Radiol Endod. 2003;96:718-26.

2. Islam MN, Cohen DM, Ojha J, Stewart CM, Katz J, Bhattacharyya I. Chronic ulcerative stomatitis: diagnostic and management challenges – four new cases and review of literature. Oral Surg, Oral Med, Oral Pathol, Oral Radiol Endod. 2007;104:194-203.

3. Carlson MW, Garlik JA, Solomon LW. Chronic ulcerative stomatitis: evidence of autoimmune pathogenesis. Oral Surg, Oral Med, Oral Pathol, Oral Radiol Endod. 2011;111:742-8.

4. Jaremko WM, Beutner EH, Kumar V, Kippling H, Condry P, Zeid MY, et al. Chronic ulcerative stomatitis associated with a specific immunologic marker. J Am Acad Dermatol. 1990;22:215-20.

5. Lee LA, Walsh P, Prater CA, Su LJ, Marchabank A, Egbert TB, et al. Characterization of an autoantigen associated with chronic ulcerative stomatitis: the CUSP autoantigen is a member of the p53 family. J Invest Dermatol. 1999;113:146-51.

6. Lorenzana ER, Rees TD, Glass M, Detweiler JG. Chronic ulcerative stomatitis: a case report. J Periodontol. 2000;71:104-11.

7. Scully C, Porter SR. The clinical spectrum of desquamative gingivitis. Semin Cutan Med Surg. 1997;16:308-13.

8. Solomon LW, Stark PC, Winter L, Kumar V, Sinha S. Elisa test for p63 antibodies in chronic ulceration stomatitis. Oral Diseases. 2010;16:151-5.

9. Liberati A, Altman DG, Tetzlaff J, Mulrow C, Gotzsche PC, Ioannidis JPA, et al. The PRISMA statement for reporting systematic reviews and meta-analyses of studies that evaluate health care interventions: explanation and elaboration. Journal of Clinical Epidemiology. 2009;62:1-34.

10. Durieux N, Vandenput S, Pasleau F. [OCEBM levels of evidence system]. Rev Med Liege. 2013;68:644-9.

11. Beutner EH, Chorzelski TP, Parodi A, Schosser R, Guin J, Cardo PP, et al. Ten cases of chronic ulcerative stomatitis with stratified

epithelium-specific antinuclear antibody. J Am Acad Dermatol. 1991;24:781-2.

12. Church LF Jr, Schosser RH. Chronic ulcerative stomatitis associated with stratified epithelial specific antinuclear antibodies: a case report of a newly described disease entity. Oral Surg Oral Med Oral Pathol. 1992;73:579-82.

13. Lewis JE, Beutner EH, Rostami R, Chorzelski TP. Chronic ulcerative stomatitis with stratified epithelium-specific antinuclear antibodies. Int J Dermatol. 1996;35:272-5.

14. Wörle B, Wollenberg A, Schaller M, Kunzelmann KH, Plewig G, Meurer M. Chronic ulcerative stomatitis. Br J Dermatol.1997;137:262-5.

15. Rinaggio J, Crossland DM, Zeid MY. A determination of the range of oral conditions submitted for microscopic and direct immunofluorescence analysis. J Periodontol. 2007;78:1904-10.

16. Fourie J, van Heerden WF, McEachen SC, van Zyl A. Chronic ulcerative stomatitis: a distinct clinical entity?. SADJ. 2011;66:119-21.

17. Jacyk WK, Fourie J, van Heerden WF. Chronic ulcerative stomatitis and lichen planus: Just a coincidence or a direct link between the two diseases?. Dermatologia Kliniczna. 2012;14:127-9.

18. Qari H, Villasante C, Richert J, Rees T, Kessler H. The diagnostic challenges of separating chronic ulcerative stomatitis from oral lichen planus. Oral Surg Oral Med Oral Pathol Oral Radiol. 2015;120:622-7.

19. Alshagroud R, Neiders M, Kramer JM, Suresh L. Clinicopathologic significance of in vivo antinuclear autoantibodies in oral mucosal biopsies. Oral Surg Oral Med Oral Pathol Oral Radiol. 2017;124:475-82.

20. Parodi A, Cozzani E, Chorzelski TP, Beutner EH, Rebora A. A molecule of about 70 kd is the immunologic marker of chronic ulcerative stomatitis. J Am Acad Dermatol. 1998;38:1005-6.

21. van der Meij EH, van der Waal I. Lack of clinicopathologic correlation in the diagnosis of oral lichen planus based on the presently available diagnostic criteria and suggestions for modifications. J Oral Pathol Med. 2003;32:507-12.

22. Solomon LW, Neiders ME, Zwick MG, Kirkwood KL, Kumar V. Autoimmunity to deltaNp63alpha in chronic ulcerative stomatitis. J Dent Res. 2007;86:826-31.

23. Dillenburg CS, Martins MAT, Almeida LO, Meurer L, Squarize CH, Martins MD, et al. Epigenetic modifications and accumulation of DNA double-strand breaks in oral lichen planus lesions presenting poor response to therapy. Medicine (Baltimore). 2015;94:e997.

Funding

None declared.

Conflict of interest

The authors declare that there is no conflict of interests regarding the publication of this paper.